# Myasthenia gravis and psoriasis vulgaris

Filiz Koc, MD, Deniz Yerdelen, MD.

## **ABSTRACT**

يعتبر الوهن العضلي اضطراب مناعي ذاتي نادر الحدوث بشكل نسبي، والذي فيه تتشكل الاجسام المضادة ضد ناقلات استيل كولين نيكوتين بعد المشبك عند الحقن العضلي العصبي. يعتبر الصداف الشائع مرض جلدي التهابي مزمن ومعاود. كما يعتبر الوهن العضلي والصداف الشائع من الأمراض ذاتية المناعة وهي مرتبطة بجينات مضادة بشرية محددة. نستعرض في هذا التقرير حالة لمريضة تبلغ من العمر في الختام، يعتبر هذا الارتباط شديد الندرة وكان يعتقد أن أسباب المرض تعتمد على الاضطراب العام للمناعة.

Myasthenia gravis is a rare autoimmune disorder in which antibodies form against acetylcholine nicotinic postsynaptic receptors at the myoneural junction. Psoriasis vulgaris is a chronic, recurring, and an inflammatory skin disease. Myasthenia gravis and psoriasis are both autoimmune diseases and correlated with specific human histocompatibility antigens. In this report, a 53-year-old woman who has myasthenia gravis accompanied with psoriasis vulgaris is presented. To conclude, this association is extremely rare and the pathogenetic etiology was thought to depend on a generalized immunological disturbance.

### Neurosciences 2009; Vol. 14 (2): 175-177

From the Department of Neurology (Koc), Faculty of Medicine, Cukurova University, and the Department of Neurology (Yerdelen), Faculty of Medicine, Baskent University, Adana, Turkey.

Received 15th December 2008. Accepted 30th January 2009.

Address correspondence and reprint request to: Assoc. Prof. Filiz Koc, Güzelyalı mah, 64 sok, Güler Apt, Kat 3/daire 3, Seyhan, Adana, Turkey. E-mail: koc.filiz@gmail.com

Myasthenia gravis (MG), is a rare autoimmune diseasecharacterized by occurring autoantibodies against postsynaptic nicotinic acetylcholine (ACh) receptors at the neuromuscular junction. The severity of clinical findings, weakness, ptosis, diplopia, and bulbar signs, fluctuates during the day, usually being

least severe in the morning and worse as the day progresses.<sup>2,3</sup> Skin lesions including psoriasis, pemphigus, vitiligo, and alopecia areata developing due to immunological factors may accompany MG.4,5 Pemphigus and vitiligo have been well documented in MG, however, alopecia areata and psoriasis have been rarely described.<sup>2-6</sup> Millions of people are affected by autoimmune diseases throughout the world. There are more than 80 autoimmune disease types and rheumatoid arthritis, discoid lupus, Addison's disease, multiple sclerosis, type 1 diabetes mellitus, inflammatory bowel disease, Hashimoto's thyroiditis, Graves disease, MG, psoriasis, and alopecia areata are the most familiar ones.<sup>5</sup> In this study, we present the clinical and laboratory findings of a 53-year-old-woman with very rarely seen psoriasis and MG association in which the etiopathogenesis is thought to be related to generalized immunologic disorder.

Case Report. A 53-year-old woman was diagnosed with MG (Osserman IIa) and developed right semi ptosis and diplopia 18 years ago. Electromyographic investigations were consistent with MG. The ACh receptor antibody level was found high [34 nmol/L (reference interval; <0.5)] and thorax CT showed a soft tissue mass with an axial diameter of 4 x 2.5 cm colored by contrast material in the thymus localization, and interpreted as thymoma of the anterior mediastina. Thymectomy was performed, and pathological examination of the thymus was consistent with lymphocyte-weighted thymoma. The patient, still on 180 mg/day pyridostigmine therapy and without any complaint developed edema and red color change in the fifth digital interphalangeal joint, consistent with arthritis, followed by erythematous and squamous papule plaques spreading to the whole body, and diffused erythematous and squamous papules in the hairy skin 4 years ago. The skin biopsy revealed hyperkeratosis in the epidermis, Munro microabscesses in the striatum corneum, decrease in granular layer, Civatte bodies with rare edema, papillary dermis, and perivascular eosinophil infiltration in the upper dermis. These findings were evaluated as psoriasis vulgaris. She had taken intermittent methotrexate 12.5 mg/day because of this disease and her complaints had prominently improved, however, the skin lesions had increased in the recent period. On physical examination, diffused erythematous and squamous papule plaques over the whole body and

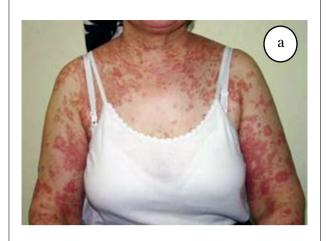

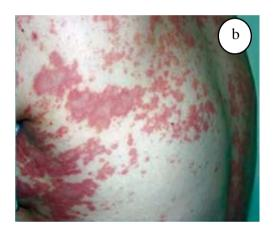

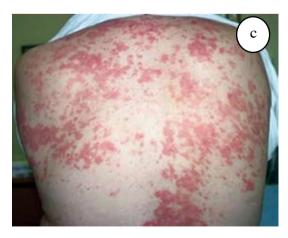

**Figure 1 -** Diffused erythematous and squamous papule plaques covering the whole body.

erythematous and squamous papules in the hairy skin were present (Figure 1). Neurological examination revealed bilaterally semi ptosis prominent in the left, facial diplegia, and 4/5 tetraparesis in proximal muscle groups. Examination of other systems was normal. Laboratory tests; total blood count, sedimentation, electrolyte, liver enzymes and other biochemical tests, hemoglobin electrophoresis, thyroid function tests, anti-thyroglobulin antibody, anti-microsomal antibody, folate, iron, ferritin, iron binding capacity, and vitamin B12 levels were normal. Rheumatic factor, anti nuclear antibody, anti DNA, lupus erythematosus cell, and hepatitis markers were negative. Antistreptolysin O and C reactive protein were normal. Control thorax CT was normal. She was given 77.5 mg/day methotrexate. Excipial lypolotion, Pirdolin shampoo, Claritin tablet, cutivate ointment + Vaseline mixture were administered. The pyridostigmine dose was gradually increased (300 mg/day).

Discussion. Myasthenia gravis (MG) is an autoimmune disease characterized by fluctuating weakness of voluntary muscle groups such as eye, face, chewing, swallowing, and shoulder and hip muscles. In this disease, autoantibodies against postsynaptic ACh receptors occur. A decrease in the numbers of ACh receptors causes progressive weakness due to prolonged use of affected muscles. The prevalence of MG is 50-125/million and the incidence is 1/300,000. The most common age at onset is the second and third decades in women, and the sixth and seventh decades in men. Rarely, familial cases can be encountered.<sup>7</sup> Psoriasis is a skin disorder characterized by well-defined patches of red raised skin called plaques, with flaky silvery white scales on top of the plaques with a benign chronic course showing improvements and attacks. The cause of psoriasis is not known exactly.8-10 Although the etiopathogenesis has not been described well, most of the findings support an autoimmune origin and abnormal keratinocyte proliferation mediated by T lymphocyte is suspected, especially in patients who have a genetic tendency.<sup>8-11</sup> The disease is clinically seen in 2 types as pustular and nonpustular psoriasis (psoriasis vulgaris). Nonpustular psoriasis (psoriasis vulgaris) effects most of the patients. Therefore, generally, psoriasis vulgaris is purposed when psoriasis is presented. Psoriasis can be seen at any age from birth to old age, however, the most common age of onset is the third decade.8-11 In our case, diffused erythematous and squamous papule plaques over the whole body and erythematous and squamous papules in the hairy skin were present and had developed at 49-years-old. The onset age of the disease is one of the atypical features of our case. According to our literature review, our patient is the third case reported

with MG and psoriasis vulgaris, <sup>6,12</sup> and due to the rarity of this condition, we wanted to draw attention to this association.

#### References

- Drachman DB. Myasthenia gravis. N Engl J Med 1994; 330: 1797-1810.
- Phillips LH. The epidemiology of myasthenia gravis. Neurol Clin 1994; 12: 263-271.
- 3. Richman DP, Agius MA. Myasthenia gravis: pathogenesis and treatment. *Semin Neurol* 1994; 14: 106-110.
- Izumi Y, Kinoshita I, Kita Y, Toriyama F, Taniguchi H, Motomura M, Yoshimura T. Myasthenia gravis with diffuse alopecia areata and pemphigus foliaceus. *J Neurol* 2002; 249: 1455-1456.
- Koc AF, Sarica Y, Denli YG, Sonmezoglu Maraklı S. Myasthenia gravis accompanied with alopecia areata. *Journal of Neuroscience* (*Turkish*) 2004; 21: 137-141.

- 6. Kwan SY, Lin JH, Su MS. Coexistence of epilepsy, myasthenia gravis and psoriasis vulgaris. *Zhonghua Yi Xue Za Zhi (Taipei)*
- Maselli RA. Pathophysiology of myasthenia gravis and Lambert-Eaton syndrome. *Neurol Clin* 1994; 12: 285-303.
- Christophers E, Mrowietz U. Psoriasis. In: Freedberg IM, Eisen AZ, Wolff K, Austen KF, Goldsmith LA, Katz SI, et al, editors. Fitzpatrick's Dermatology in General Medicine. 5th ed. New York (NY): McGraw-Hill Company; 1999. p. 495-521.
- 9. Odom RB, James WD, Berger TG. Psoriasis. In: Odom RB, James WD, Berger TG, editors. Andrews' Diseases of the Skin: Clinical Dermatology. 9th ed. Philadelphia (PA): WB Saunders; 2000. p. 218-235.
- Camp ROR. Psoriasis. In: Champton RH, Burton JL, Burns DA, Breathnach SM, editors. Textbook of Dermatology. 6th ed. Oxford (UK): Blackwell Science Ltd; 1998. p. 1633-1643.
- Dawber RPR, de Berker D, Wojnarowska F. Disorder of hair. In: Champion RH, Burton JL, Burns DA, Breathnach SM, editors. Textbook of Dermatology. 6th ed. Oxford (UK): Blackwell Science Ltd; 1998. p. 2869-2973.
- 12. Brand CA, Littlejohn GO. Psoriatic arthritis and myasthenia gravis. *J Rheumatol* 1984; 11: 244.

#### Related topics

Kocabay G, Alisir S, Serdaroglu P, Sever MS, Ecder T. Myasthenia gravis associated with nephrotic syndrome. *Neurosciences* 2006; 11: 217-218.

Afifi AK. Myasthenia gravis from Thomas Willis to the present. *Neurosciences* 2005; 10: 3-13.

Jacob PC, Tharakan JT, Chand PR, Koul RL, Chacko AP. Clinical profile of myasthenia gravis in the Sultanate of Oman. *Neurosciences* 2003; 8: 171-172.