Tolerability of propofol in Wada testing

Faisal A. Alsallom, MBBS, Shobhit Sinha, MBBS, FRCP, Fahmi M. Alsenani, MBBS, MSc, Fawziah A. Bamogaddam, MD, Saeed H. Wahass, PhD, Aurora B. Canillo, BS, Khurram A. Siddiqui, MBBS, FRCP.

ABSTRACT

الأهداف: تقييم الأعراض الجانبية لمادة البروبوفول (Propofol) عند استخدامها في اختبار ال (Wada) لدى مرض الصرع العرب وتحديدا صرع الفص الصدغي ومقارنة النتائج بالدراسات المنشورة حاليا.

الطريقة: تعتبر هذه الدراسة دراسة وصفية لسلسلة من حالات متتالية والتي أجريت في مدينة الملك فهد الطبية بالرياض في المملكة العربية السعودية. شملت الدراسة تسع حالات 3 ذكور و6 إناث بين يناير 2009م و ديسمبر 2012م. قدر معدل عمرالمرضى بـ 26 سنة والانحراف معياري بـ 5.8. ولوحظ بأن 3 من المرضى مصابين بصرع الفص الصدغي الأيمن بينما هنالك 6 مصابين بصرع الفص الصدغي الأيسر. عند إجراء اختبار ال (Wada) تلقى كل مريض 10 ملجم من البروبوفول (Propofol) لتقييم كل فص دماغي من خلال حقن المادة في لليسرى بعد 30 دقيقة من ذهاب أثر البروبوفول (Propofol). لليسرى بعد 30 دقيقة من ذهاب أثر البروبوفول (Propofol). لاحظنا أثناء العملية تغيرات في التخطيط الكهربائي للدماغ متصفة ببطء وظهور موجات لدلتا في فترة زمنية تتراوح بين 5 إلى 18 ثانية من حقن البروبوفول (Propofol) وقد اجريت اختبارات النفسية العصبية على تحديد مواقع الذاكرة واللغة.

النتائج: استطعنا تحديد الفص الدماغي السائد المتحكم بالنطق عند 8 مرضى. كما استطعنا تحديد الفص الدماغي السائد المتحكم بالذاكرة عند 6 مرضى. أما عن الأثار الجانبية الملحوظة فهي كالتالي: رعشة مؤقتة، ألم في العين، ألم في الوجه، ضيق مؤقت في جزء من الشريان السباتي، وشعور بالنشوة. ولم يشعر أي من المرضى بانخفاض في ضغط الدم.

الخاتمة: وجدنا أنه من المعقول استخدام مادة البروبوفول (Propofol) في اختبار ال (Wada). ووجدنا أيضا أن الأعراض الجانبية الملحوظة بسيطة ،لكننا ننصح بمتابعة ضغط الدم خلال الاختبار.

Objective: To assess the tolerability of propofol (PF) in Wada test in an Arab population with temporal lobe epilepsy (TLE).

Methods: This observational study with consecutive sampling took place in King Fahad Medical City, Riyadh, Saudi Arabia. Nine consecutive patients with mean (\pm SD) age of 26 (\pm 5.8) years, 6 males and 3 females, underwent Wada test between January 2009 and December 2012. Six of them had left TLE, and 3 had right TLE. Each patient received 10 mg of PF in the internal carotid artery (ICA). Right hemispheric injection was followed by left hemisphere injection after 30 minutes. During the procedure, EEG monitoring showed changes within 5-18 seconds of injection as hemispheric delta slowing. Neuropsychological tests were carried out for localization of memory and language.

Results: We were able to lateralize speech dominance in 8 patients and memory dominance in 6 patients. Peri-procedural complications included transient euphoria (n=1), transient spasm of ICA (n=1), eye pain (n=1), facial pain (n=1), and generalized tremulousness (n=2). None of the patients exhibited a symptomatic drop in blood pressure.

Conclusions: We found that PF is well tolerable for the Wada test, with minimally significant complications, although blood pressure should be closely monitored.

Neurosciences 2014; Vol. 19 (3): 218-223

From the Departments of Neurology (Alsallom, Alsenani, Bamogaddam, Canillo), Neuroradiology (Alsenani), and Neuropsychology (Wahass), National Neurosciences Institute, King Fahad Medical City, Riyadh, Kingdom of Saudi Arabia, the Department of Medicine (Sinha) Division of Neurology, Al-Mafraq Hospital, Abu Dhabi, and the Department of Neurology (Siddiqui), Medical Institute, Al-Ain Hospital, Al-Ain, United Arab Emirates.

Received 9th October 2013. Accepted 17th June 2014.

Address correspondence and reprint request to: Dr. Faisal A. Alsallom, Neurology Department, Neurosciences Institute, King Fahad Medical City, PO Box 59046, Riyadh 11525, Kingdom of Saudi Arabia. Tel. +966 (11) 2889999 Ext. 13975. Fax. +966 (11) 2889999 Ext. 11391. E-mail: faisal_alsallom@hotmail.com / neurology.khurram@yahoo.co.uk

Wada test has been the gold standard for lateralization of speech and memory since 1960, when it was first introduced by Juhn Wada.¹ The basic concept of the Wada procedure is to inject an anesthetic agent into the brain (through the carotid artery) to sedate one hemisphere transiently in order to localize the dominant hemisphere.¹ Patients with temporal lobe epilepsy (TLE) who are candidates for temporal lobe resection are at risk of postsurgical language and/or memory impairment.² The best agent used for the Wada test is sodium amytal (SA) due to its low toxicity, high efficacy, and adequate duration of action.³ However, SA is facing worldwide shortage, which necessitated the search for other alternatives.⁴ Propofol (PF) was proposed as a potential alternative.⁴ The objective of our study was to assess the tolerability of PF in the Wada test in an Arab population with TLE.

Methods. Patient information. This study was approved by King Fahad Medical City (KFMC) Institutional Review Board (IRB) in Rivadh, Kingdom of Saudi Arabia. This observational study with consecutive sampling took place in KFMC. Nine consecutive patients underwent Wada test between January 2009 and December 2012. All patients had a baseline brain MRI, video-EEG recording, and a pre-surgical neuropsychological assessment composed of Addenbrooke's Cognitive Examination-Revised (ACE-R),⁵ handedness questionnaire,⁶ Stanford-Binet Intelligence scale,7 Hospital Anxiety and Depression Scale (HADS),8 and daily memory questionnaire (currently being tested in another study). These questionnaires were in Arabic, given the language barrier, and were tested before being part of the standard neuropsychological evaluation of all patients admitted to the Epilepsy Monitoring Unit (EMU) in KFMC, especially if they were candidates for epilepsy surgery. Outcome was measured by comparing pre- and post-epilepsy surgery neuropsychological parameters. Looking at the outcomes with no drop in functional eloquence proved its validity. Potentially included patients are those who were diagnosed with TLE and were candidates for temporal lobectomy/lobotomy. Age range of the selected population for the procedure was between 18 and 65 years. Patients were excluded if they had history of coagulopathy, carotid dissection,

Disclosure. This study was supported by the National Neurosciences Institute, King Fahad Medical City, Riyadh, Kingdom of Saudi Arabia. allergy to the contrast or anesthetic agent, elevated serum creatinine, were not fit for surgery (for example, cardiopulmonary risk, major medical problems), or were unable to communicate efficiently during the procedure (for example, deafness). Patients were also excluded from the procedure if their ACE-R score were less than 67 or if they were mentally retarded as per Stanford-Binet Intelligence Scale. Patient selection was according to the Helsinki Declaration.⁹ All patients consented and received a detailed explanation on the nature, risks, and benefits of the procedure.

Wada test. Since SA was not available, PF was chosen as an alternative, based on efficacy, safety profile, feasibility, potential side-effects, and several studies in the literature pertaining to the usage of PF in Wada.¹⁰⁻¹⁷ The manufacturer of PF is AstraZeneca, London, England, United Kingdom. The procedure was carried out by a team that included an interventional neurologist, epileptologist, and a neuropsychologist. In each patient, 10 mg bolus of PF was injected into the internal carotid artery (ICA) via a catheter inserted through the right femoral artery, except for one patient who received 15 mg bilaterally. Neither continuous infusion nor maintenance doses were given. We began by injecting the right ICA first, evaluated the left hemisphere, and then injected the left ICA with a 30-minute interval between. The patient was monitored for both motor and electrographic changes. Prior to PF injection, the patient was asked to raise the contralateral arm to observe for weakness clinically, and count from one to 10 in numerical order to observe for speech arrest. In addition, patients were under continuous EEG monitoring to observe for any electrographic changes. The EEG demonstrated high amplitude theta and delta slowing of the ipsilateral hemisphere 5-18 seconds after the injection of propofol (Figure 1). We assessed both hemispheres in the same session with 30-minutes interval between, during which baseline motor, speech, and electrographic activity were restored (Figure 2).

Lateralization of the language and memory. The duration of neuropsychological assessment was approximately 2 minutes and 30 seconds. The expressive and receptive language elements were mainly evaluated through counting and performing orders. The patient was shown 5 different objects and was asked to name them. Thereafter, the patient was given 4 different instructions that can be executed. The main elements of memory assessed were both recall (verbal and non-verbal) and recognition. The patient was shown 5 familiar objects and was asked if he/she recognizes them or not. During the test, the patient was shown 5 objects and 3 words and was asked to memorize them.

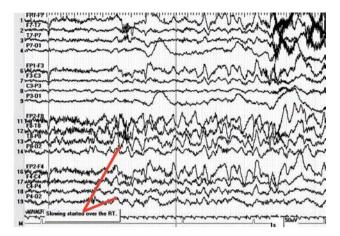

Figure 1 - Electroencephalogram paper speed 30 seconds per epoch, high amplitude theta and delta slowing starts on right hemispheric channels, seen 5-18 seconds after injection of propofol.

The patient was asked to recall these objects and words as soon as the effect of PF wore-off. These elements were the major determinants of lateralization based on previous studies.¹⁰⁻¹⁷

Results. Once PF was injected, we noticed weakness of the contralateral side and aphasia if the involved hemisphere were the dominant one in which the patient stopped counting, could not obey commands, communicate with the neuropsychology team, recognize or memorize objects and words. Motor weakness and aphasia were observed within 5-18 seconds of PF injection. These were simultaneous with EEG changes.

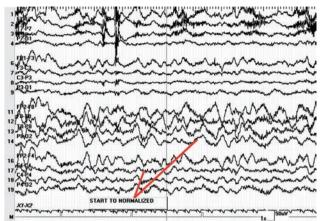

Figure 2 - Electroencephalogram (EEG) paper speed 30 seconds per epoch, EEG starts to normalize, see reduction in amplitude of the slowing.

Both motor and electrographic changes reverted back to baseline within 10-12 minutes. Out of 9 patients, with mean (\pm SD) age 26 (\pm 5.8) years, 6 were males, and 3 were females. Eight were right-handed, and only one was left-handed. Six of the right-handed patients had left TLE, and 2 had right TLE. The left-handed patient had right TLE. All patients had MRI findings: 3 patients were found to have left mesial temporal sclerosis (MTS), 2 had right MTS, and 4 had altered hippocampal morphology. Only one patient was documented to have abnormal cognitive functions (Addenbrooke's Cognitive Examination - Revised 77/100) (Table 1). We were able to lateralize speech in 8 patients, and memory

Table 1 - Demographic details and summary of results of 9 patients undergoing Wada test.

Patient	Age	Gender	Handedness	Side of TLE	Side of memory predominance	Side of language predominance	MRI
1*	26	Female	Right	Left	Left	Left	Left mesial temporal sclerosis
2^{\dagger}	28	Female	Right	Left	Left	Left	Left mesial temporal sclerosis
3	23	Male	Right	Right	Left	Left	Right mesial temporal sclerosis
4 [‡]	27	Male	Right	Left	Bilateral	Left	Left mesial temporal sclerosis
5	24	Male	Right	Left	Left	Left	Altered left hippocampal morphology
5	24	Male	Right	Left	Left	Left	Altered left hippocampal morphology
7	24	Male	Left	Right	Bilateral	Bilateral	Bilateral mesial temporal sclerosis
8 ^{§,**}	19	Male	Right	Left	Bilateral	Left	Altered right hippocampal morphology right mesial temporal sclerosis
9**	40	Female	Right	Right	Left	Left	Altered morphology of left posterior temporal lobe and right anterior frontal lobe

MTS - mesial temporal sclerosis, TLE - temporal lobe epilepsy, MRI - magnetic resonance imaging, *Baseline abnormal cognitive function (Addenbrooke's Cognitive Examination – Revised: 77/100), †received 15 mg both hemispheres, ‡developed transient euphoria, §developed transient spasm in the internal carotid artery, facial pain, eye pain, and required a repeated propofol dose, **experienced shivering in 6 patients. One patient was left-handed and had bilateral representation of language and memory. All right-handed patients had a left-sided representation of language. However, 2 out of 6 right-handed patients had bilateral representation of memory, while the rest had left-sided representation of memory. All 6 patients with left TLE had language predominance in the same side. From the 3 patients who had right TLE, 2 had left-sided representation of language while one had bilateral representation (Table 1).

Adverse effects. One subject experienced behavioral changes after the resolution of PF effect in both sides. He was talkative, curious, disoriented, and speaking incoherently. In addition, 2 subjects experienced shivering during the procedure, and one subject complained of eye pain and facial pain ipsilateral to the site of the ICA injection. The latter developed transient segmental spasm of the ICA. This same patient required an additional 10 mg PF due to lack of effect with the first dose. The ICA spasm occurred only with the first injected dose. The average blood pressure measured for all patients immediately after the procedure was 116/66 mm Hg. None of the patients exhibited a symptomatic drop in blood pressure. The lowest recorded systolic blood pressure was 106 mm Hg. All subjects were able to complete the procedure, testing both hemispheres in the same session. Aside from the mentioned adverse events, no major events were noted.

Discussion. Propofol, an alkylphenol, is a lipid soluble anesthetic agent with rapid onset of action (30 seconds), and rapid rate of distribution (2-4 minutes).^{18,19} It is metabolized in the liver and excreted mainly through urine.^{18,19} Propofol was first tried, by Bazin et al²⁰ in 1998, and by Silva et al²¹ in 2000. Both tried it on a single patient and recorded successful results. In terms of side-effects, the former reported perception of intense blue light, while the latter reported a hot sensation in the head. Thereafter, several studies assessed the efficacy and adverse events of PF. With respect to adverse events, we encountered: shivering, facial pain, and eye pain. Mikuni et al¹² performed a case-series of 58 patients in which they studied the side-effects of PF in Wada test. They classified the side-effects into 3 categories: Grade 1 symptoms included pain, shivering, face contortion, lacrimation, laughing, and apathy. Grade 2 symptoms included confusion, involuntary movement, head and eye version. Grade 3 symptoms included seizure-like activity described as increased muscle tone with twitching and rhythmic movements or tonic posturing. Grade 1 and 2 symptoms were also seen with SA.¹² Some of these adverse events were

also reported by Takayama et al,13 Mikati et al,11 and Magee et al.²² It has been suggested that post-anesthetic shivering associated with PF, although not fully understood, is due to a thermoregulatory phenomenon associated with hypothermia.^{23,24} As for facial pain and eye pain, it has been proposed that they occur due to peripheral anastomosis and cross-filling between the internal carotid and external carotid arteries.¹² A study¹⁰ showed that selective middle cerebral artery (MCA) injection of PF was associated with a lower incidence of such side-effects; thus, supporting the "anastomosis" hypothesis. Although we did not encounter any of the grade 3 symptoms in our study, it has been reported that the frequency of grade 3 symptoms increased in patients older than 55 years, after a second injection of PF greater than 10 mg, and/or a total dose of PF greater than 20 mg.12

One of our subjects failed to elicit a response and developed transient segmental ICA spasm. Thereafter, we bypassed the segment of spasm and gave an additional 10 mg of PF, which was successful without any sideeffects. Propofol possesses vasodilatory properties,^{18,19} and this may explain the relatively low systolic blood pressure. Thus, it is probable that vasospasm was secondary to the guide-wire or the catheter (namely, iatrogenic). Mechanically induced vasospasm has been reported in the literature as a complication of angiography, and is mostly self-limited.^{25,26} Interestingly, a patient developed transient euphoria characterized by talkativeness, curiosity, and was asking many questions. However, there was an element of confusion to this picture and he was speaking incoherently rather than combativeness as reported in previous studies.^{11-13,22} It has been reported that IV PF might be associated with euphoria, and it might have an addictive effect.^{27,28} A possible explanation might be an increase in dopamine concentration in the nucleus accumbens, as seen in drug abusers, promoting drug seeking behavior.^{18,19}

In terms of efficacy, it was not possible to compare PF to SA since it was not available. However, we were able to lateralize speech dominance in 8 patients, and memory dominance in 6 patients (Table 1). We also found that the recovery time (both clinically and electrophysiologically) ranged between 10-12 minutes. Three studies^{11,13,22} compared PF to SA. Takayama et al¹³ were able to lateralize language and memory in 12 and 9 out of 12 patients, as opposed to 52 and 41 out of 55 patients with SA. They also noticed that the recovery time of muscle power, after the injection, was shorter with PF, while time to verbal and non-verbal response was shorter with amobarbital. Thus, they concluded that PF is a useful alternative to amobarbital in Wada

test. Mikati et al¹¹ compared 25 patients injected with PF to 15 injected with amobarbital. They noticed that the time to verbal and non-verbal responses and time to motor power 3/5 were not significantly different between the 2 groups. Magee et al²² retrospectively reviewed the records of 129 patients who underwent Wada test over an interval of 5 years. Interestingly, they did not find a significant difference between PF and amobarbital in regards to length of time to end of hemiplegia, correlated with memory scores, pass/ fail rates, and frequency and type of side-effects. In our study, one patient had bilateral representation of language and memory. It has been reported that lefthandedness and left-hemispheric lesions increase the likelihood of bilateral representation of language.²⁹ This patient was indeed left-handed and had bilateral MTS.

Other agents have also been studied as potential alternatives for SA in Wada test. These include pentobarbital, methohexital. etomidate. and secobarbital. Secobarbital has been shown to be effective and relatively safe in Wada test.¹⁴ Reported sideeffects include visual changes and epileptic episodes.¹⁴ Moreover, there have been some concerns regarding its availability.³ Methohexital, a rapid-acting barbiturate, has proven to be a successful alternative to amobarbital in Wada test.¹⁵ However, methohexital may have potential epileptogenic properties.¹⁵ A retrospective chart review study of 760 patients who underwent Wada test by either amobarbital or methohexital concluded that patients with a previous history of epilepsy may be at higher risks of developing seizures after methohexital injection.⁵ Pentabarbital, a short acting barbiturate, has shown to be equivalent to amobarbital for language and memory lateralization in Wada test. Unfortunately, a patient experienced transient respiratory depression after hyperventilating for 3 minutes.¹⁶ Etomidate - a rapid-acting, non-barbiturate, hypnotic agent - showed similar efficacy to amobarbital. Its rapid duration of action necessitates an infusion pump, and maintenance doses.³ Moreover, it has been reported to cause interictal epileptiform activity.¹⁷ In addition, it puts patients at risk of adrenal suppression especially if critically ill.^{30,31}

Propofol is a reasonable alternative for SA. Its relatively short duration of action allows us to assess both hemispheres in one session without the need of maintenance doses. Adverse events are mostly benign and reversible. Selective MCA seems to decrease the incidence of adverse events, but requires a highly skilled neurointerventionalist. Precautions should be taken since propofol may induce seizure-like activity, although not encountered in our study. Transient ICA spasm is probably secondary to guide-wire or catheter rather

than being caused by PF. But if persistent, Wada should be aborted to avoid cerebrovascular compromise. Blood pressure should also be monitored. Euphoria was an unusual side-effect. Precautions should be exercised in patients with a documented history of bipolar disorder or are predisposed to experience such symptoms. Language lateralization was successfully achieved in most patients. Interestingly, left-handedness and left-sided lesions increase the chance of bilateral representation of language, which carries a prognostic value, in terms of outcome of TLE surgery. The limitations of our study are small sample size, the fact that it is an observational study, and the lack of a control group. A randomized controlled trial with larger sample size is needed to better assess the efficacy and adverse effects of propofol in comparison to SA.

In summary, we believe that PF is a reasonable alternative for SA in Wada test. The relatively short duration of action allowed us to examine both hemispheres in the same session. Side-effects noticed include eye pain, shivering, and facial pain. Selective MCA may decrease the incidence of these side-effects, but requires a skillful neurointerventionalist. In addition, we noticed 2 additional side-effects that were not mentioned in the previous studies;^{10-13,20-22} euphoria and transient ICA spasm. Transient ICA spasm may be reversible, but if persistent, and severe, Wada should be aborted.

References

- Wada J, Rasmussen T. Intracarotid injection of sodium amytal for the lateralization of cerebral speech dominance. 1960. J *Neurosurg* 2007; 106: 1117-1133.
- 2. Baxendale S. The Wada Test. *Curr Opin Neurol* 2009; 22: 185-189.
- 3. Mariappan R, Manninen P, McAndrews MP, Cohn M, Tai P, Valiante T, et al. Intracarotid etomidate is a safe alternative to sodium amobarbital for the Wada Test. *J Neurosurg Anesthesiol* 2013; 25: 408-413.
- 4. Patel A, Wordell C, Szarlej D. Alternatives to sodium amobarbital in the Wada test. *Ann Pharmacother* 2011; 45: 395-401.
- Larner AJ, Mitchell AJ. A meta-analysis of the accuracy of the Addenbrooke's Cognitive Examination (ACE) and the Addenbrooke's Cognitive Examination-Revised (ACE-R) in the detection of dementia. *Int Psychogeriatr* 2014; 26: 555-563.
- 6. Coren S. The left-hander syndrome: the causes and consequences of left-handedness. New York (NY): The Free Press; 1992.
- 7. Roid GH, Barram RA. Essentials of Stanford-Binet Intelligence Scales (SB5) Assessment. 1st ed. Hoboken (NJ): Wiley; 2004.
- 8. Bjelland I, Dahl AA, Haug TT, Neckelmann D. The validity of the Hospital Anxiety and Depression Scale. An updated literature review. *J Psychosom Res* 2002; 52: 69-77.
- Carlson RV, Boyd KM, Webb DJ. The revision of the Declaration of Helsinki: past, present, and future. *Br J Clin Pharmacol* 2004; 57: 695-713.

- Fujii M, Miyachi S, Matsubara N, Kinkori T, Takebayashi S, Izumi T, et al. Selective propofol injection into the M1 segment of the middle cerebral artery (MCA Wada test) reduces adverse effects and enhances the reliability of the Wada test for determining speech dominance. *World Neurosurg* 2011; 75: 503-508.
- 11. Mikati MA, Naasan G, Tarabay H, El Yamen S, Baydoun A, Comair YG. Intracarotid propofol testing: a comparative study with amobarbital. *Epilepsy Behav* 2009; 14: 503-507.
- Mikuni N, Takayama M, Satow T, Yamada S, Hayashi N, Nishida N, et al. Evaluation of adverse effects in intracarotid propofol injection for WADA test. *Neurology* 2005; 65: 1813-1816.
- Takayama M, Miyamoto S, Ikeda A, Mikuni N, Takahashi JB, Usui K, et al. Intracarotid propofol test for speech and memory dominance in man. *Neurology* 2004; 63: 510-515.
- Yamaguchi T, Shojima M, Delashaw JB Jr, Watanabe E. Wada test using secobarbital sodium (Ional) to determine language dominance. *Br J Neurosurg* 2011; 25: 203-209.
- Loddenkemper T, Möddel G, Dinner DS, Kim H, Schuele SU, Alexopoulos AV, et al. Language assessment in Wada test: comparison of methohexital and amobarbital. *Seizure* 2009; 18: 656-659.
- Kim JH, Joo EY, Han SJ, Cho JW, Lee JH, Seo DW, et al. Can pentobarbital replace amobarbital in the Wada test? *Epilepsy Behav* 2007; 11: 378-383.
- Kowacs PA, Mattei TA, Goulart CR, da Rocha SF, Ramina R, Simão CA, et al. Seizure-like activity during etomidate-modified Wada test interfere with the evaluation of cognitive functions? *Arq Neuropsiquiatr* 2011; 69: 846-847.
- Rang HP, Dale MM, Ritter JM, Flower RJ, Henderson G, editors. General anaesthetic agents. In: Rang and Dale's Pharmacology. 7th ed. London (UK): Churchill Livingstone Elsevier; 2012. p. 492-502.
- Reves JG, Glass P, Lubarsky DA, McEvoy MD, Martinez-Ruiz R. Intravenous Anesthetics. In: Miller RD, editor. Miller's Anesthesia. 7th ed. Philadelphia (PA): Churchill Livingstone Elsevier; 2012. p. 719-768.

- Bazin JE, Picard P, Gabrillargues J, Dordain M. Propofol administered via the carotid artery to achieve a Wada test. *Can J Anaesth* 1998; 45: 707-708.
- Silva TM, Hernández-Fustes OJ, Bueno ML, Varela AM, Machado S. The Wada test with propofol in a patient with epilepsy. *Arq Neuropsiquiatr* 2000; 58: 348-350.
- 22. Magee JA, Pender NP, Abrahams S, Thornton J, Delanty N, Fortune GM. A comparison of propofol and amobarbital for use in the Wada test. *Seizure* 2012; 21: 399-401.
- 23. Jo YY, Kwak HJ, Lee MG, Lim OK. Effect of palonosetron on postanesthetic shivering after propofol-remifentanil total intravenous anesthesia. *J Anesth* 2013; 27: 535-540.
- 24. Röhm KD, Riechmann J, Boldt J, Suttner SW, Piper SN. Total intravenous anesthesia with propofol and remifentanil is associated with a nearly twofold higher incidence in postanesthetic shivering than desflurane-fentanyl anesthesia. *Med Sci Monit* 2006; 12: CR452-CR456.
- 25. Coon AL, Colby GP, Mack WJ, Feng L, Meyers P, Sander Connolly E Jr. Treatment of mechanically-induced vasospasm of the carotid artery in a primate using intra-arterial verapamil: a technical case report. *BMC Cardiovasc Disord* 2004; 4: 11.
- Vijayvergiya R, Otaal PS, Bagga S, Modi M. Symptomatic carotid vasospasm caused by a distal-protection device during stent angioplasty of the right internal carotid artery. *Tex Heart Inst J* 2010; 37: 226-229.
- Bonnet U. [Assessment of the addictive risk of propofol]. Fortschr Neurol Psychiatr 2011; 79: 442-452.
- Koopmann A, von der Goltz C, Hermann D, Kiefer F. Propofol addiction initiated by anesthetic use. *Am J Psychiatry* 2011; 168: 211-212.
- 29. Möddel G, Lineweaver T, Schuele SU, Reinholz J, Loddenkemper T. Atypical language lateralization in epilepsy patients. *Epilepsia* 2009; 50: 1505-1516.
- Van den Heuvel I, Wurmb TE, Böttiger BW, Bernhard M. Pros and cons of etomidate - more discussion than evidence? *Curr Opin Anaesthesiol* 2013; 26: 404-408.
- 31. Hartle AJ, Peel PH. Etomidate puts patients at risk of adrenal crisis. *BMJ* 2012; 345: e7444.

Related articles

Abou-Khalil BW. Is the Wada test necessary prior to epilepsy surgery? *Neurosciences* 2003; 8: 214-217.

Loring DW, Meador KJ, Westerveld M. The Wada test in the evaluation for epilepsy surgery. *Neurosciences* 2000; 5: 203-208.