Clinical Image

Submitted by: Ramachandiran Nandhagopal, MBBS, DM.

From the Neurology Unit, Department of Medicine, College of Medicine and Health Sciences, Al-Khod, Muscat, Oman. Address correspondence to: Dr. Ramachandiran Nandhagopal, Neurology Unit, Department of Medicine, College of Medicine and Health Sciences, Al-Khod, Muscat, Oman. E-mail: drrnandagopal@gmail.com

Notice: Authors are encouraged to submit quizzes for possible publication in the Journal. These may be in any specialty, and should approximately follow the format used here (maximum of 2 figures). Please address any submissions to: Editor, Saudi Medical Journal, Prince Sultan Military Medical City, PO Box 7897, Riyadh 11159, Kingdom of Saudi Arabia. Tel. +966 (11) 4777714 Ext. 42841. E-mail: info@smj.org.sa

An adult with focal neurological deficits and inter-arm blood pressure difference

Clinical Presentation

A 62-year-old man, with no vascular risk factors or prior history of myocardial infarction, presented to the emergency department after experiencing a sudden collapse while driving. Neurological consultation was sought for a Glasgow coma scale of 9/15 and transient acute right hemiparesis 6 hours after the onset of his initial symptom. He scored 13 points on National Institute of Health stroke scale (maximum possible score of 42). His brachial systolic blood pressure was unequal: 90 mm Hg in the right arm and 120 mm Hg in the left arm. Imaging scans of brain (Figure A & B) and blood vessels (Figure C) were obtained.

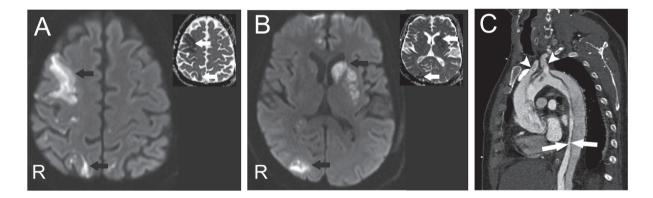

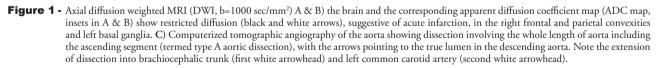

Questions

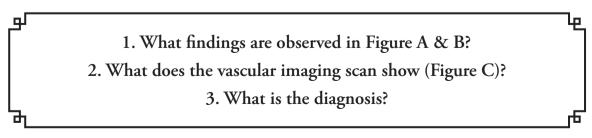

doi: 10.17712/nsj.2015.4.20150042



Clinical Image

Answers

- 1. Cranial diffusion weighted MRI (Figures A & B) and corresponding apparent diffusion coefficient map (insets in answer Figures A & B) revealed multiple, acute infarctions (arrows) in the right frontal and parietal areas, and left basal ganglia.
- 2. Computed tomographic angiography showed the dissection of ascending, arch, and descending aorta (white arrows pointing to the true lumen) extending into the brachiocephalic trunk and left common carotid artery (arrowheads) (Figure C)
- 3. Type A aortic dissection, causing bilateral carotid dissection, accounted for bilateral, multifocal acute infarctions in both cerebral hemispheres.

Discussion

Aortic dissection that involves the ascending aorta is termed type A aortic dissection and is a rare cause of acute ischemic stroke.¹ Bedside monitoring of pulses and blood pressure in both arms could aid in suspecting aortic dissection in stroke patients with altered mental status (especially in those who could not provide history of chest or abdominal pain). An inter-arm pressure difference of more than 20 mm Hg is abnormal and suggests an underlying vascular disease such as aortic dissection or subclavian stenosis.² If aortic dissection is suspected or confirmed, thrombolytic therapy should be avoided in the case of hyperacute presentation (within 4.5 hours of ischemic stroke onset). This patient presented beyond the thrombolytic time window and the extension of the dissection into bilateral cervical carotid arteries accounted for multiple infarctions in the bilateral carotid distribution (Figure 1). He was considered unsuitable for surgical (repair such as segmental resection and interposition of Dacron graft) or endovascular intervention, as there was an extensive dissection involving the ascending, arch and descending aorta along with complications/poor prognostic factors such as preoperative bilateral ischemic stroke and renal dysfunction as a result of ischemic nephropathy. He was managed conservatively and died of a fatal cardiac arrest 7 days later. Beta-blockers are utilized for treating high blood pressure in aortic dissection with a target systolic blood pressure of 100-120 mm Hg and heart rate of 60-80/minute.³

References

- 1. Bossone E, Corteville DC, Harris KM, Suzuki T, Fattori R, Hutchison S, et al. Stroke and outcomes in patients with acute type A aortic dissection. *Circulation* 2013; 128: S175-S179.
- Clark CE, Taylor RS, Shore AC, Ukoumunne OC, Campbell JL. Association of a difference in systolic blood pressure between arms with vascular disease and mortality: a systematic review and meta-analysis. *Lancet* 2012; 379: 905-914.
- 3. Tsai TT, Nienaber CA, Eagle KA. Acute aortic syndromes. Circulation 2005; 112: 3802-3813.