Migration of the distal catheter of the ventriculoperitoneal shunt in hydrocephalus patients

Mohammed Z. Allouh, DDS, PhD, Mohammed M. Al Barbarawi, MD, CHSM, Mohammed H. Hiasat, MBBS, CHSM, Bashar A. Abuzayed, MD.

ABSTRACT

تعتبر هجرة القثطار القاصي للتحويلة البطينية الصفاقية من الحالات النادرة قليلة الانتشار و التي تكون عادة غير مصحوبة بأية أعراض أو مضاعفات، و لكنها في بعض الأحيان قد تكون مصحوبة بمضاعفات خطيرة. من هذه المضاعفات وجود عدوى إلتهابية، أو خلل في عمل التحويلة نتيجة إنبعاج أو كسر، أو التقرير: عرضنا حالة لهجرة القثطار القاصي للتحويلة الصفاقية عبر جدار البطن السليم إلى الخارج لدى طفل يبلغ من العمر 5 سنوات و مصاب بمرض موا الرأس. وكذلك قمنا بمراجعة علمية للحالات المشابهة و المنشرة خلال 20 سنة الماضية سواء كانت مع مراجعة هذه الحالات، لاحظنا عدم وجود أي إختلاف في معدل حدوث الهجرة الخارجية عر مناطق الضعف المختلفة فيه. معدل حدوث الهجرة الخارجية عبر مناطق الضعف أو المناطق مع مراجعة هذه الحالات، لاحظنا عدم وجود أي إختلاف في السليمة في جدار الجسم.

Distal catheter migration of a ventriculoperitoneal shunt (VPS) is a rare but serious complication. It is usually asymptomatic. However, it can be further complicated by the presence of co-infections, interruption of the shunt, and/or disturbances in penetrated organ function. In this report, we presented a case of spontaneous complete extrusion of the distal end of a VPS catheter through the intact abdominal wall in a 5-year-old boy with hydrocephalus. We also reviewed and analyzed the literature for similar cases of complete extrusion of the distal end of a VPS catheter, through an intact or a potential weakness in the body wall, in the last 20 years. From the reviewed literature, we did not observe any difference (p>0.05)in the incidence of this complication between cases with an intact or a potential weakness in the body wall.

Neurosciences 2017; Vol. 22 (4): 298-302 doi: 10.17712/nsj.2017.4.20170137

From the Department of Anatomy (Allouh), Division of Neurosurgery (Al Barbarawi, Hiasat), Department of Neuroscience, Faculty of Medicine, Jordan University of Science & Technology, and from Division of Neurosurgery (Abuzayed), Department of Neuroscience, King Abdullah University Hospital, Irbid, Jordan. Received 28th February 2017. Accepted 14th July 2017.

Address correspondence and reprint request to: Dr. Mohammed Z. Allouh, Department of Anatomy, Faculty of Medicine, Jordan University of Science & Technology, Irbid, Jordan. E-mail: m_allouh@just.edu.jo ORCID ID:orcid.org/0000-0003-0105-6260

Ventriculoperitoneal shunt (VPS) installation **V** is a widely used method in hydrocephalus treatment. However, it is associated with a number of complications relating to the proximal and distal ends of the shunt, with complications at the distal end occurring more frequently.¹ Distal abdominal complications may include obstruction, disconnection, pseudocyst formation, peritonitis, hydroceles, and catheter migration. Kanojia et al² reported that the incidence of distal VPS migration accounts for approximately 10% of all VPS complications. Distal VPS migration can have different presentations. The catheter may penetrate through hollow viscera (e.g., the heart, intestine, stomach, and urinary bladder). It may also penetrate through an intact or a potential weakness (e.g., the inguinal canal or umbilicus) in the abdominal wall, or through the gastrointestinal tract to exit either transorally or transanally.¹ In general, distal VPS migration usually remains asymptomatic for a prolonged period. However, it may be exacerbated by the presence of co-infections that can be life threatening. The most common complications associated with distal VPS migration are meningitis and ventriculitis.^{1,2}

Herein, we present a case of spontaneous extrusion of the distal VPS catheter through the intact abdominal wall at an area unrelated to the surgical incision. Both clinical and radiological findings along with

Disclosure. The authors declare no conflicting interests, support or funding from any drug company.



the treatment regimens are discussed. In addition, we reviewed similar cases in the literature in order to improve the understanding and management of this complication.

Case Report. *History and presentation.* A 5-year-old boy, with a previous VPS insertion and Apert syndrome, presented with spontaneous complete extrusion of the distal end of a VPS catheter through the intact abdominal wall (Figure 1). At 1-month of age, the patient underwent a VPS installation for congenital hydrocephalus. His medical record showed no previous shunt revisions were conducted until presentation. On admission, he was conscious and had no neurological deficits. Physical examination revealed an old scar in the right subcostal region due to the previous VPS insertion. The distal peritoneal catheter protruded from the left paraumbilical region of the abdominal wall.

Laboratory findings and treatment intervention. Laboratory findings were essentially within normal limits. The cerebrospinal fluid (CSF) culture was negative and an abdominal computed tomography (CT) scan did not reveal any intra-abdominal pathology. A prophylactic antibiotic regimen that consisted of ceftriaxone (50 mg/kg twice daily) and vancomycin (15 mg/kg twice daily) was commenced 24 hours prior to surgical replacement of the shunt. The entire shunt system was replaced with a Strata[®] VPS. The distal peritoneal catheter was found to be adherent to the greater omentum and a small laparotomy was necessary by the pediatric surgeon to detach it (Figure 2). *Postoperative course.* He had an uneventful postoperative course. Prophylactic antibiotic treatment was continued for the duration of the hospital stay. Serial postoperative CSF cultures were negative and a postoperative CT scan demonstrated a reduction in ventricular size. He was discharged after 8 days with scheduled follow-up appointments. At 6-months follow-up, he was doing well.

Discussion. Despite being a serious condition, the exact cause of distal VPS migration is usually not determined. However, several hypotheses have been proposed. Akyüz et al³ reported that when the distal end of the catheter adheres to a nearby viscera or body wall, it will initiate an inflammatory response that weakens the viscera or body wall, and the distal end of the catheter will gradually protrude through it. Sridhar et al⁴ suggested that distal VPS migration may occur due to the firmness of the type of catheter used. This hypothesis is supported by the observation that there is reduced occurrence of distal VPS migration when using softer, more flexible catheters.² In addition, other authors have speculated that distal VPS extrusion through the body wall may occur due to focal wound dehiscence, poor host immunity, inappropriate surgical technique, or ischemic necrosis of the dermis.^{5,6}

Additional contributing factors for distal VPS migration may include the patients' age, as well as the length of the distal catheter inside the peritoneal cavity. For example, we noticed that most cases of distal VPS migration described in the literature have occurred

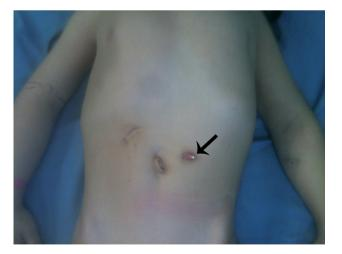

Figure 1 - Extrusion of the distal end of a ventriculoperitoneal shunt catheter (arrow tip) through the intact abdominal wall in a 5-year-old male with Apert syndrome.

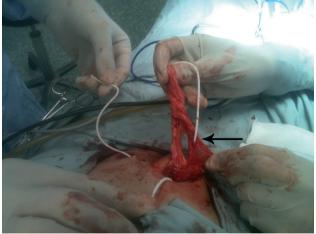

Figure 2 - Laparotomy procedure for the detachment of a migrated distal ventriculoperitoneal shunt catheter (arrow tip) from the greater omentum in a 5-year-old male with Apert syndrome.

Ventriculoperitoneal catheter migration ... Abu Talha et al

References	Cases (n)	Extrusion type	Extrusion site	Age at presentation (yrs)	Post-insertion duration (yrs)
Nourisamie et al, ¹⁰ 2001	1	Intact	Left thigh	<1 (10 mo)	<1 (2 mo)
Pandey et al, ¹¹ 2003	1	Intact	Left posterior auricular region	10.5	<1 (6 mo)
Schulz and Labram,12 2006	1	Intact	Epigastric region	26	14
	4	Intact	Right lumbar region	<1 (3-6 mo)	<1 (1-3 mo)
Kanojia et al,² 2008		Intact	Cervical region		
		Intact	Cervical region		
		Weakness	Umbilical region		
Borkar et al, ⁵ 2008	1	Intact	Right anterior chest wall	14	3
Vural et al, ¹³ 2008	1	Intact	Sacrococcygeal region	<1 (7 mo)	<1 (7 mo)
Birbilis et al, ⁸ 2009	1	Intact	Left paraumbilical region	33	1
Silva Neto et al, ⁹ 2011	1	Intact	Right posterior abdominal wall	5	5
Dağtekin et al,14 2011	1	Intact	Umbilical region	2	1.7
Panigrahi et al, ¹⁵ 2012	2	Intact	Epigastrium	<1 (7 mo)	<1 (3 mo)
		Intact	Epigastrium	14	8
Oktay et al, ¹⁶ 2015	1	Intact	Right lumbar region	1	1
Rehm et al, ¹⁷ 1997	1	Weakness	Scrotum	46	4
Esposito et al, ¹⁸ 1998	1	Weakness	Umbilicus	14	N/A
Wani et al, ¹⁹ 2002	1	Weakness	Umbilicus	1.5	<1 (6 mo)
Silav et al, ²⁰ 2002	1	Weakness	Umbilicus	N/A	N/A
Chan et al, ²¹ 2003	1	Weakness	Left lumbar wound scar	70	6
de Aquino et al, ²² 2006	1	Weakness	Umbilicus	1.6	N/A
Eser et al, ²³ 2006	1	Weakness	Umbilicus	<1 (3 mo)	<1 (3 mo)
Kella et al, ²⁴ 2008	1	Weakness	Umbilicus	1.5	1.4
Kumar et al, ⁶ 2010	1	Weakness	Umbilicus	<1 (3 mo)	<1 (3 mo)
De Jong et al, ⁷ 2011	1	Weakness	Umbilicus	38	38
		Weakness	Neck wound scar		1.4
Ghritlaharey et al, ²⁵ 2012	4	Weakness	Anterior chest wall wound scar	<12	2
		Weakness	Upper right abdomen wound scar		<1 (2 mo)
		Weakness	Umbilicus		<1 (3 mo)
Aras et al, ²⁶ 2013	1	Weakness	Posterior abdominal wall wound scar	1.8	<1 (8 mo)
Fleissig et al, ²⁷ 2013	1	Weakness	Umbilicus	82	2.3

Table 1 - Literature review of cases of complete extrusion of the distal end of a ventriculoperitoneal shunt catheter in the last 20 years
--

in early childhood. This may be attributed to the weak musculature at this period of life that may ease penetration of the catheter through the viscera or body wall. In addition, we speculate that a longer catheter may have a higher tendency to migrate than a shorter one. However, further studies are required to confirm these hypotheses.

When spontaneous extrusion of the distal catheter of a VPS through the abdominal wall is detected, a course of prophylactic antibiotics should be administered immediately and the shunt system must be replaced completely.^{5,7} During removal of the extruded shunt system, it is important to avoid pulling the distal end proximally in order to prevent the spread of infection from the extrusion site. If there is no peritoneal or skin infection then the VPS catheter can be removed without laparotomy. Laparotomy is indispensable in the presence of peritonitis and in cases where the catheter has adhered to components of the peritoneum. After complete removal of the existing shunt system, reinsertion of a new shunt system may be performed in the same session, provided that the CSF culture was negative. However, if an infection is suspected then an external ventricular drainage system is placed and an intravenous course of antibiotics is administered.^{8,9} Serial CSF sampling is subsequently carried out until 2 consecutive, negative

Table 2 - Frequency of extrusion of the distal catheter of a
ventriculoperitoneal shunt in hydrocephalus patients over the
last 20 years.

Extrusion type	n (%)	
Intact	14 (45.2)	
Weakness	17 (54.8)	
Umbilical	11 (35.5)	
Wound scar	5 (16.1)	
Inguinal	1 (3.2)	
Total	31 (100)	

culture results are obtained.² Finally, reinsertion of a new shunt system can be performed. A review of the literature for cases of complete catheter extrusion in the last 20 years identified 24 studies reported on 31 cases of external distal VPS migration. Detailed information regarding these cases is provided in Table 1. Of these 31 cases, 14 (~45%) had the distal catheter extruded through the intact body wall, while the remaining 17 cases (~55%) had the catheter extruded through a potential weakness in the body wall. A summary for the frequencies of different extrusion types is provided in Table 2. No significant difference in the incidence of distal VPS catheter extrusion was observed between cases through an intact body wall and cases through potential weakness in the body wall (p=0.59, chi-square goodness of fit test). This may indicate that the presence of a potential weakness in the body wall is not a predisposing factor for external migration of the distal VPS catheter.

In conclusion, migration of the distal VPS catheter is a rare but serious complication that is associated with a high morbidity and mortality rate. Proper management of distal VPS migration should include a course of prophylactic antibiotics and complete replacement of the shunt system, with laparotomy, if required (peritonitis or adhesion). In addition, strict follow-up should be performed for serial CSF cultures and in order to ensure correct functioning of the new shunt system. This study suggests that the presence of a potential weakness in the body wall may not be a predisposing factor for VPS catheter extrusion.

Acknowledgments. The authors would like to thank Dr. Suhair M. Qudsieh and Dr. Waleed F. Dabbas for their valuable comments on an earlier draft of this manuscript.

References

 Allouh MZ, Al Barbarawi MM, Asfour HA, Said RS. Migration of the Distal Catheter of the Ventriculoperitoneal Shunt in Hydrocephalus: A Comprehensive Analytical Review from an Anatomical Perspective. *Clin Anat* 2017; 30: 821-830.

- Kanojia R, Sinha SK, Rawat J, Wakhlu A, Kureel S, Tandon R. Unusual ventriculoperitoneal shunt extrusion: experience with 5 cases and review of the literature. *Pediatr Neurosurg* 2008; 44: 49-51.
- Akyüz M, Uçar T, Göksu E. A thoracic complication of ventriculoperitoneal shunt: symptomatic hydrothorax from intrathoracic migration of a ventriculoperitoneal shunt catheter. *Br J Neurosurg* 2004; 18: 171-173.
- Sridhar K, Sharma BS, Kak VK. Spontaneous extrusion of peritoneal catheter through intact abdominal wall. *Clin Neurol Neurosurg* 1988; 90: 373-375.
- Borkar SA, Satyarthee GD, Khan RN, Sharma BS, Mahapatra AK. Spontaneous extrusion of migrated ventriculoperitoneal shunt catheter through chest wall: a case report. *Turk Neurosurg* 2008; 18: 95-98.
- Kumar B, Sharma SB, Singh DK. Extrusion of ventriculoperitoneal shunt catheter. *Indian J Pediatr* 2010; 77: 336.
- De Jong L, Van Der Aa F, De Ridder D, Van Calenbergh F. Extrusion of a ventriculoperitoneal shunt catheter through an appendicovesicostomy. *Br J Neurosurg* 2011; 25: 115-116.
- 8. Birbilis T, Theodoropoulou E, Matis G. Spontaneous externalization of peritoneal catheter through the abdominal wall in a patient with hydrocephalus: a case report. *Cases J* 2009; 2: 6898.
- Silva Neto AR, Bezerra MJ, Farias MC, Câmara RL. Unusual extrusion of ventriculoperitoneal shunt. *Acta Neurochir (Wien)* 2011; 153: 203-204.
- Nourisamie K, Vyas P, Swanson KF. Two unusual complications of ventriculoperitoneal shunts in the same infant. *Pediatr Radiol* 2001; 31: 814-816.
- Pandey P, Suri A, Singh AK, Mahapatra AK. Brain abscess--an unusual complication of ventriculo-peritoneal shunt. *Indian J Pediatr* 2003; 70: 833-834.
- Schulz UG, Labram EK. A healthy lifestyle leading to a rare ventriculo-peritoneal shunt complication. Br J Neurosurg 2006; 20: 173-174.
- Vural M, Cosan TE, Ilhan H. Ventriculoperitoneal shunt catheter spontaneously protruding through the skin at the sacrococcygeal region. *Pediatr Neurosurg* 2008; 44: 261-262.
- Dağtekin A, Karabağ H, Avci E, Nayci A, Bağdatoğlu C. A rare complication with ventriculoperitoneal shunt in pediatric cases. *Ege J Med* 2011; 50: 65-68.
- Panigrahi S, Mishra SS, Das S, Tripathy L, Pattajoshi AS. Spontaneous extrusion of peritoneal catheter of ventriculoperitoneal shunt through the intact abdominal wall: report of two cases. *J Pediatr Neurosci* 2012; 7: 228-230.
- Oktay K, Erkoc YS, Ethemoglu KB, Olguner SK, Sarac ME. Spontaneous extrusion of ventriculoperitoneal shunt catheter through the right lumbar region: a case report and review of the literature. *Pediatr Neurosurg* 2015; 50: 336-338.
- Rehm A, Bannister CM, Victoratos G. Scrotal perforation by a ventriculoperitoneal shunt. *Br J Neurosurg* 1997; 11: 443-444.
- Esposito Č, Porreca A, Gangemi M, Garipoli V, De Pasquale M. The use of laparoscopy in the diagnosis and treatment of abdominal complications of ventriculo-peritoneal shunts in children. *Pediatr Surg Int* 1998; 13: 352-354.
- Wani AA, Ramzan A, Wani MA. Protrusion of a peritoneal catheter through the umblicus: an unusual complication of a ventriculoperitoneal shunt. *Pediatr Surg Int* 2002; 18: 171-172.
- Silav G, Tun K, Dolgun H, Unlu A, Selcuki M. The spontaneous umbilical perforation of the distal end of ventriculoperitoneal shunt. *Neurochirurgie* 2002; 48: 128-130.

- 21. Chan Y, Datta NN, Chan KY, Rehman SU, Poon CY, Kwok JC. Extrusion of the peritoneal catheter of a VP shunt system through a gastrostomy wound. *Surg Neurol* 2003; 60: 68-69.
- 22. de Aquino HB, Carelli EF, Borges Neto AG, Pereira CU. Nonfunctional abdominal complications of the distal catheter on the treatment of hydrocephalus: an inflammatory hypothesis? Experience with six cases. *Childs Nerv Syst* 2006; 22: 1225-1230.
- Eser O, Dogru O, Aslan A, Kundak AA. Umbilical perforation: an unusual complication of a ventriculoperitoneal shunt. *Childs Nerv Syst* 2006; 22: 1509-1510.
- Kella N, Rathi PK, Qureshi MA. Umbilical perforation: a rare complication of entriculoperitoneal shunt. J Coll Physicians Surg Pak 2008; 18: 644-645.
- 25. Ghritlaharey RK, Budhwani KS, Shrivastava DK, Srivastava J. Ventriculoperitoneal shunt complications needing shunt revision in children: a review of 5 years of experience with 48 revisions. *Afr J Paediatr Surg* 2012; 9: 32-39.
- 26. Aras M, Altaş M, Serarslan Y, Akçora B, Yilmaz A. Protrusion of a peritoneal catheter via abdominal wall and operated myelomeningocele area: a rare complication of ventriculoperitoneal shunt. *Childs Nerv Syst* 2013; 29:1199-1202.
- 27. Fleissig K, Hattingen J, Wilkens L, Förster C, Gaab MR, Burger R. Spontaneous umbilical cerebrospinal fluid fistula due to transdermal dislocation of the ventriculoperitoneal distal shunt ending--a case report. *J Neurol Surg A Cent Eur Neurosurg* 2013; 74: 64-67.

REFERENCES

* References should be primary source and numbered in the order in which they appear in the text. At the end of the article the full list of references should follow the Vancouver style.

Unpublished data and personal communications should be cited only in the * .text, not as a formal reference

The author is responsible for the accuracy and completeness of references * .and for their correct textual citation

When a citation is referred to in the text by name, the accompanying * .reference must be from the original source

* Upon acceptance of a paper all authors must be able to provide the full paper for each reference cited upon request at any time up to publication.

* Only 1-2 up to date references should be used for each particular point in the text.

Sample references are available from: http://www.nlm.nih.gov/bsd/uniform_requirements.html