Neurometabolic disorders and congenital malformations of the central nervous system

Ahmed Y. BoAli, MD, Majid Alfadhel, MD, Brahim Tabarki, MD.

ABSTRACT

تشوهات كل من الجهاز العصبي المركزي والاضطرابات العصبية شائعة، في المقام الأول في مجموعات شديدة القرابة. يمكن أن تؤدي الاضطرابات العصبية العصبية إلى اضطرابات في نمو الدماغ من خلال آليات متعددة تشمل العجز في استقلاب الطاقة، ونقص المغذيات الحرجة، وتراكم الركائز السمية العصبية، والشذوذ في مكونات الغشاء الخلوي، والتداخل في مسارات إشارات الخلية إلى الخلية. تشمل الحالات الشاذة التي تمت ملاحظتها وجود الجسم الغائب أو نقص الصبغة الجسدي، وعيوب المخ خط الوسط، وتشوهات في القشرة المخية، والمخيخ وجذع الدماغ.

Both malformations of the central nervous system and neurometabolic disorders are common, mainly in highly consanguineous populations. Both metabolic pathways and developmental pathways are closely related and interact with each other. Neurometabolic disorders can lead to disturbances in brain development through multiple mechanisms that include deficits in energy metabolism, critical nutrient deficiency, accumulation of neurotoxic substrates, abnormality in cell membrane constituents, and interference in cell-to-cell signaling pathways. The anomalies observed include absent or hypoplastic corpus callosum, midline brain defects, and malformations of the cortex, the cerebellum and the brain stem. Early diagnosis of an underlying inherited neurometabolic disorders is critical for the institution of treatment, which may positively influence prognosis, and allow for proper genetic counseling. In this review, we discuss those disorders in which the structural brain malformation is a dominant feature, and propose a practical approach that will permit a physician to investigate, and treat these disorders.

Neurosciences 2018; Vol. 23 (2): 97-103 doi: 10.17712/nsj.2018.2.20170481

From the Divisions of Pediatric Neurology (BoAli, Tabarki), Department of Pediatrics, Prince Sultan Military Medical City, and from King Abdullah International Medical Research Centre (Alfadhel), King Saud bin Abdulaziz University for Health Sciences, Genetic Division (Alfadhel), Department of Pediatrics, King Abdulaziz Medical City, Ministry of National Guard-Health Affairs, Riyadh, Kingdom of Saudi Arabia.

Received 12th October 2017. Accepted 27th December 2017.

Address correspondence and reprint request to: Dr. Brahim Tabarki, Division of Neurology, Department of Pediatrics, Prince Sultan Military Medical City, Riyadh, Kingdom of Saudi Arabia. E-mail: btabarki@hotmail.com

 $B_{(CNS)}$ and inherited neurometabolic disorders are common, mainly in highly consanguineous populations.^{1,2} Many neurometabolic disorders are well known to be associated with structural brain defects. peroxisomal disorders, mucopolysaccharidoses, and Smith-Lemli-Opitz syndrome are among the earliest examples of metabolic disorders with significant dysmorphology profiles.3 However, large studies are lacking, and the literature contains only a few small series of patients and many individual case reports.⁴⁻¹² One possible explanation is that, in patients with developmental disorders, intellectual disability, or epilepsy, malformation of the CNS system serves as satisfactory explanation for the clinical manifestations, and these imaging findings might discourage some clinicians from further investigating for possible underlying diseases.

Advances in neuroimaging, particularly MRI/ MR spectroscopy, now enable the diagnosis of malformations of the CNS and may offer important clues for any underlying neurometabolic disorders.^{13,15} Furthermore, advances in genetics, and molecular biology have improved our understanding of the control of CNS development and maturation. Metabolic and developmental pathways are closely related and interact

Disclosure. Authors have no conflict of interests, and the work was not supported or funded by any drug company.



with each other. Though an acquired condition, folic acid deficiency and malformation of the neural tube highlight the close relation between metabolism and structural defects. Folate is known to play a fundamental role in embryonic development. Experimental studies demonstrate that inactivation of genes in the folate pathway results in malformations of the neural tube, and craniofacial structures. The use of folic acid containing supplements in the periconceptional period decreased the occurrence of neural tube defects, and possibly other birth defects in the offspring of women, by 40-60%.¹⁶

Careful assessment of patients with structural brain defects and the recognition of possible underlying inherited metabolic disease are important to providing a possible treatment, an accurate prognosis and genetic counseling. The most recent literature regarding mechanisms of brain development and malformations in the context of neurometabolic disorders, and future research are discussed.

Normal brain development. Congenital anomalies of the CNS are extremely complex and are best studied by correlation with embryological development. Modern neuroembryology integrates descriptive morphogenesis about the parts of the CNS with insights into molecular genetic programming and data enabled by cell-specific tissue. Although an extensive review about this topic is not presented in this article, the basic events in normal brain development including the four stages, are summarized in Table 1.

Mechanisms of malformation of the CNS in inherited metabolic diseases. Most malformations of the CNS are best understood in the context of aberrations of normal developmental processes that result in abnormal structure and function. The cause of structural brain defects can be infectious, genetic/metabolic, environmental, or multifactorial.¹⁷ Early malformations are usually disorders of genetic expression along gradients of the three axes of the neural tube, defective segmentation, or mixed lineages of individual cells. Later, disorders mainly involve cellular migrations, axonal path finding, synaptogenesis, and myelination. There is a close link between the in utero metabolic environment, including adaptation of energy, carbohydrate, lysosomal and aminoacid metabolism, and the development of the fetus and fetal organ maturation. Disturbances of distinct metabolic pathways could therefore be of significant relevance in utero, and may influence intrauterine growth and health. Production of a toxic or energy-deficient intrauterine milieu, modification of the content and function of membranes, or disturbance

of the normal expression of intrauterine genes may be responsible for fetal intrauterine compromise and developmental disorders.

The 5 main mechanisms involved in malformative metabolic syndromes are summarized in Table 2. These mechanisms can be isolated or can occur in combination. These mechanisms include energy deprivation, accumulation of toxic metabolites, substrate/nutriments insufficiency, and cell membrane receptor and cell signaling abnormalities.

Brain malformations in Smith-Lemli-Opitz syndrome and in mitochondrial disease are classical examples of the relationship between CNS malformation and inherited neurometabolic disorders.^{18,19} In Smith-Lemli-Opitz syndrome, neurodevelopmental abnormalities are seen in about one-third of patients, and involve mainly midline and para-midline structures. These structural brain abnormalities include ventriculomegaly, hypoplastic frontal lobes, dysgenesis of the corpus callosum, and, in some patients, cerebellar hypoplasia.¹⁸ Formation of midline brain structures occurs between 3 and 12 weeks' gestation and involves molecular signals that regulate neural tube patterning. Cholesterol serves as an essential co-factor for an important ventral patterning protein, sonic hedgehog. Sonic hedgehog may also play a role in the patterning of dorsal midline structures. Holoprosencephaly, a failure of the forebrain to separate into 2 hemispheres, occurs around the 5th week of gestation. Abnormal sterol levels during embryologic brain development have been shown to disrupt early midline patterning processes, and may represent a mechanism of disease for these malformations. Cholesterol is also involved in myelin structure, membrane lipid raft distribution, activity-dependent synaptic plasticity, and neurosteroid formation.²⁰

common developmental The most brain abnormality associated with mitochondrial disease is complete or partial agenesis of the corpus callosum, a defect of axonal projection. This is commonly found in patients with pyruvate dehydrogenase deficiency and fumarase deficiency. Other anomalies include pachygyria, heterotopias, or pontocerebellar hypoplasia. Pathogenesis of cerebral developmental anomalies in mitochondrial disease involve an energy deficit, accumulation of toxic metabolites such as lactic acid, deficiency of neurotransmitters, or a combination of these factors.19-21

Common brain malformations associated with neurometabolic disorders. In developed countries, birth defects contribute significantly to infant mortality rates, and are the leading cause of perinatal mortality in some countries.¹⁷ Malformations of the CNS are
 Table 1 - Normal brain development.

Stage 1: Dorsal induction: Formation and closure of the neural tube

- Occurs at 3-5 weeks of gestation

- Three phases: neurulation, canalization, retrogressive differentiation

- Malformations of dorsal induction: anencephaly, exencephaly, cephaloceles, Arnold-Chiari malformations and spinal dysraphism

Stage 2: Ventral induction: Formation of the brain segments and face

- Occurs at 5-10 weeks of gestation

-Three vesicles (prosencephalon, mesencephalon, and rhombencephalon) form the cerebral hemispheres/thalamus, midbrain, and

cerebellum/brain stem respectively.

- Development of face

- Malformations of ventral induction: holoprosencephaly, Dandy-Ŵalker malformation, cerebellar hypoplasia/dysplasia, Joubert syndrome, rhombencephalosynapsis, optic dysplasia, pituitary abnormalities and facial anomalies.

Stage 3: Migration and histogenesis

- Occurs at 2-5 months of gestation

- Neuronal migration from germinal matrix to the cortex

- Cortical organization

- Failure of migration: abnormal gyration patterns (heterotopias, simplified gyria, polymicrogyria), schizencephaly, corpus callosum agenesis/hypoplasia.

- Failure of histogenesis: aqueductal stenosis, arachnoid cysts, megalencephaly, micoencephaly, neurocutaneous syndromes, congenital vascular malformation, and congenital neoplasms of the brain.

Stage 4: Myelination

- Begins at 6 months of gestation; matures by 3 years.

- Myelination proceeds from caudal to rostral, from posterior to anterior regions; and from central to peripheral locations.

- Failure: leukodystrophies, metabolic disorders.

Table 2 - Mechanisms of malformation of the central nervous system in inborn errors of metabolism.

Energy deprivation and defective cell respiration

Aerobic metabolism in the brain tends to increase during periods of rapid neuronal proliferation, differentiation, and migration.

Examples: Pyruvate dehydrogenase deficiency, respiratory chain deficiencies

Accumulation of neurotoxic metabolites

Intracellular accumulation of metabolites, such as glycine, lactic acid, or sulfites can produce direct neurotoxic effects.

Examples: nonketotic hyperglycinemia, sulfite oxidase deficiency

Defects within cellular signaling pathways

Inborn errors of metabolism may have regulatory effects on the molecules involved in cell-to-cell signaling, an essential phenomena for organogenesis. Example: Smith-Lemli-Opitz syndrome

Alterations in the biophysical properties of cell membranes

The biophysical properties of cell membranes has a key role in the regulation of the cell physiology. Membrane clustering of receptors and ligands allows the formation of concentration gradients that are critical for axonal guidance. Cholesterol deficiency within membranes affects fluidity, potentially interfering with efficient anchoring of tyrosine kinase receptors and diffusibility of signaling molecules, resulting in disruption of signaling gradients. Example : Glu-1 deficiency syndrome, Smith-Lemli-Opitz syndrome

Interrelationships of subcellular organelle functions

Several subcellular organelles participate in the cholesterol biosynthetic pathway: the cytosol, mitochondria, and peroxisomes. Sequential steps in the pathway are compartmentalized and distributed among these organelles. Disturbance in peroxisomal function affects cholesterol biosynthesis. Example: Zellweger syndrome

the third commonly observed malformations after cardiovascular system malformations and renal system. CNS malformations are much higher in populations with high consanguinity: 5.6/1000 in Saudi Arabia, compared to 2.3/1000 in Western countries.¹ Several case series and case reports highlight the association of brain malformation with inherited neurometabolic disorders. Bamforth reported a 17% association among such patients,⁷ while Prasad et al. reported a 15% association among such patients.⁴ Dobyns, drew attention to the association of agenesis of the corpus callosum and cortical malformations in nonketotic hyperglycinemia.¹⁰ Recent studies using diffusion-weighted imaging and diffusion tensor imaging in patients with nonketotic hyperglycinemia showed the presence of white matter microstructural alterations, and other non specific brain atrophy. The corpus callosum atrophy can be part of these atrophic changes.²² Nissenkorn et al⁶ and Gropman et al¹² suggested that inborn errors of metabolism play causal

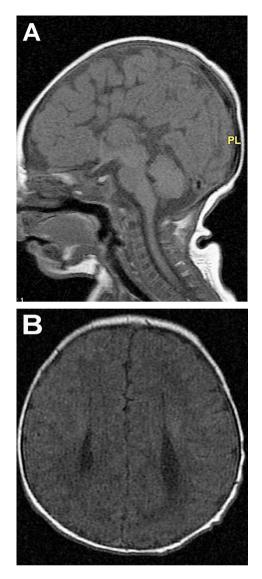

Figure 1 - MRI brain a) sagittal sequence, b) axial sequence. Total agenesis of the corpus callosum in a 7 days old boy with nonketotic hyperglycinemia

roles in the development of cerebral malformations. Congenital malformations of the CNS in the context of inherited neurometabolic disorders include mainly corpus callosum agenesis (Figure 1), midline brain defects, cerebellar/pontocerebellar malformations, and cortical malformations (Figure 2). Table 3 summarizes the common inherited neurometabolic disorders and associated malformations of the CNS.

Practical approach. The recognition of an inherited neurometabolic disorder as the cause for a congenital brain malformation has implications for both the care of the patient, mainly in treatable conditions, and for genetic counseling. Brain malformation can be the

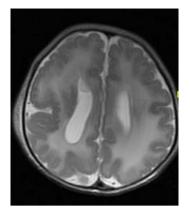

Figure 2 - MRI brain, axial T2-sequence. Cortical malformation (polymicrogyri) in a patient with Zellweger disease. Note also the abnormal white matter signal.

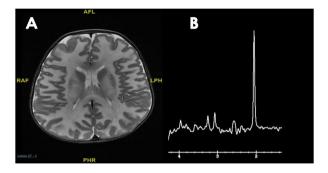

Figure 3 - MRI brain a) axial T2 weighted image of 5 months old patient with Canavan disease demonstrates diffuse abnormal white matter signal; and b) MR spectroscopy showing markedly elevated N-acetylaspartic acid peak.

dominant feature and mask an underlying inherited neurometabolic disorders.

The main challenge is determining which metabolic work-up should be performed following the discovery of a brain malformation by neuroimaging in a patient with developmental disorders, intellectual disability, or epilepsy. Conventional MRI and /MR spectroscopy are essential to delineate the anatomical and metabolic abnormalities respectively, and may give an important clue for an underlying inherited metabolic diseases. The MR spectroscopy is becoming an important adjunct to MRI in the diagnosis of metabolic disorders: specific MRS patterns are found in Canavan disease (elevated n-acetylaspartate) (Figure 3), cerebral creatine deficiency (reduced creatine), and nonketotic hyperglycinemia (presence of glycine), but in most inherited metabolic disease, the MRS findings are not specific.

Three scenarios can be proposed.

1. *Known phenotype.* This is the case of a known, already individualized phenotype: corpus callosum

Table 3 - Common brain malformation associated with neurometabolic disorde	ers.
--	------

Brain malformation	Corpus Callosum	Cerebrum	Cerebellum	Brainstem	Germinolytic cysts	Vessels
Nonketotic hyperglycinemia ²⁵	CC dysgenesis	Ventriculomegaly	Vermis hypoplasia, mainly the inferior part			
Pyruvate dehydrogenase deficiency ²⁶	CC dysgenesis	-Subcortical heterotopias -Pachygyria -Polymicrogyria	-Cerebellar hypoplasia -Hypoplastic dentate nuclei -Mega cisterna magna	Brainstem hypoplasia	++	
Mitochondriopathies ^{21,27}	CC dysgenesis	Ventriculomegaly Cortical dysplasia			++	
Congenital disorder of glycosylation (PMM2-CDG) ²⁸			Cerebellar hypoplasia	Pontine hypoplasia		
ALG8-CDG ²⁹ ALG3-CDG ³⁰	CC hypoplasia	Ventriculomegaly		Pons		
				hypoplasia		
Zellweger syndrome ³¹	CC dysgenesis	-Polymicrogyria -Pachygyria -Periventricular heterotopias	Cerebellar hypoplasia		+++	
Smith-Lemli-Opitz syndrome ¹⁸	Absent or hypoplastic CC	Ventriculomegaly Holoprosencephaly Hippocampal hypoplasia Frontal lobes hypoplasia	Cerebellar hypoplasia			
Mucolipidosis ³²	CC dysgenesis		Cerebellar hypoplasia	Pontine hypoplasia		
Fumaric aciduria ³³		Polymicrogyria Ventriculomegaly Open opercula				
Bifunctional enzyme deficiency ³⁴						
Adenylosuccinate lyase deficiency ³⁵	Thin corpus callosum	-wide sylvian fissures with operculum hypoplasia -Lissencephaly	++			
Neu-laxova syndrome (inborn error of serine metabolism) ²⁴	Absence of CC	Ventriculomegaly Simplified gyri	Cerebellar hypoplasia	Hypoplastic brain stem		
Carnitine palmitoyltransferase II deficiency ³⁶		Abnormal migration disorders	Dandy-Walker malformation			
Menkes disease ³⁷						tortuous and elongated intracranial vessels
Sulfite oxidase deficiency ³⁸ Glutaric aciduria type I ³⁹		-Widened operculum -Dilatation of the subarachnoid spaces -Underdeveloped frontotemporal lobes -Incomplete hippocampal inversion -Large cavum septum pellucidi	Cerebellar hypoplasia			
Glutaric aciduria type II ⁴⁰	CC dysgenesis	-Pachygyria -Subcortical heterotopias	Cerebellar hypoplasia			
Pyridoxine dependent epilepsy ^{41,42}	-Thinning of the isthmus of the CC -Ventriculomegaly -Heterotopias		-Cerebellar hypoplasia -mega cisterna magna			
Krabbe disease ⁴³	L					Thick optic nerve and chiasma
Maternal phenylketonuria44	CC dysgenesis					cinasina
Asparagine synthetase deficiency ⁴⁵		Simplified gyri		Pontine hypoplasia		
Pyruvate carboxylase deficiency ⁴⁶		Subcortical heterotopias			++	
Mucopolysaccharidoses type I and II ⁴⁷	-Enlarged perivascular spaces -Ventriculomegaly		-Enlarged perivascular spaces -Mega cisterna magna -Macrocerebellum			

agenesis (Figure 1a & Figure 1b) associated with early onset intractable seizures and burst suppression pattern on the EEG should orient to nonketotic hyperglycinemia. Another common example is the combination of corpus callosum agenesis with congenital lactic acidosis, typical for pyruvate dehydrogenase deficiency. In these cases, the metabolic investigation should target the suspected diagnosis.

2. *#phenotype plus: brain malformation associated with systemic manifestations#*. The phenotype here includes severe neurological manifestations that are greater than expected with malformations alone or are associated with systemic manifestations such as hepatosplenomegaly or ophthalmologic findings. The work-up should include tandem-mass-spectrometry, urinary organic acid-, and amino acid-profiles, cholesterol, 7-dehydrocholesterol and very long chain fatty acid; measurements of blood lactate, pyruvate, and acylcarnitines profiles. These tests may help to recognize errors of amino acid, galactose metabolism, cholesterol abnormalities, or abnormalities in the energy metabolism.

Isolated brain malformation: the role of next 3. generation sequencing. The recent availability of genomic tools that are largely unaffected by phenotyping bias has ushered in a new era of molecular diagnostics and revealed many surprising findings that could not have been predicted solely on clinical grounds. Interestingly, Miller syndrome, a known dysmorphology syndrome for many years, was the first Mendelian disorder to be solved by next generation sequencing, and turned to be an inborn error of pyrimidine metabolism.²³ The discovery of genetic defects will link to the metabolic defects. Several gene discoveries expand our understanding of the link between the developmental pathway and the metabolic pathway; neu-laxova syndrome is a typical example which clearly demonstrate the role of disturbance of serine metabolism, and brain abnormalities.24

In conclusion, congenital brain malformations are not uncommon in the context of inherited metabolic disorders, especially those affecting energy metabolism, and the work-up of congenital brain malformations should include inherited neurometabolic disorders. Inherited neurometabolic disorders can lead to disturbances in brain development through multiple mechanisms that include deficits in energy metabolism, critical nutrient deficiency, accumulation of neurotoxic metabolites, abnormality in cell membrane constituents, and interference in cell-to-cell signaling pathways. The anomalies observed include neural tube defects, absent or hypoplastic corpus callosum, midline brain defects, malformations of the cortex, the cerebellum and the brain stem.

Early diagnosis of an underlying inherited neurometabolic disorders is critical for the institution of treatment, which may positively influence clinical outcome, and inform future genetic counseling.

Acknowledgment. The authors gratefully acknowledge Prof. Kalthoum Tlili, Department of Radiology, and Dr. Amal AlAlhashem, Department of Pediatrics, Prince Sultan Military Medical City, Riyadh, Kingdom of Saudi Arabia for the critical review of the manuscript, and their valuable comments and advice.

References

- Majeed-Saidan MA, Ammari AN, AlHashem AM, Al Rakaf MS, Shoukri MM, Garne E, et al. Effect of consanguinity on birth defects in Saudi women: results from a nested case-control study. *Birth Defects Res A Clin Mol Teratol* 2015; 103: 100-104.
- Alfadhel M, Al Othaim A, Al Saif S, Al Mutairi F, Alsayed M, Rahbeeni Z, et al. Expanded Newborn Screening Program in Saudi Arabia: Incidence of screened disorders. *J Paediatr Child Health* 2017; 53: 585-591.
- 3. Hunter AG. Medical genetics: 2. The diagnostic approach to the child with dysmorphic signs. *CMAJ* 2002; 167: 367-372.
- Prasad AN, Malinger G, Lerman-Sagie T. Primary disorders of metabolism and disturbed fetal brain development. *Clin Perinatol* 2009; 36: 621-638.
- Brassier A, Ottolenghi C, Boddaert N, Sonigo P, Attié-Bitach T, Millischer-Bellaiche AE, et al. [Prenatal symptoms and diagnosis of inherited metabolic diseases]. *Arch Pediatr* 2012; 19: 959-969. French
- Nissenkorn A, Michelson M, Ben-Zeev B, Lerman-Sagie T. Inborn errors of metabolism: a cause of abnormal brain development. *Neurology* 2001; 56: 1265-1272.
- Bamforth FJ, Bamforth JS, Applegarth DA. Structural anomalies in patients with inherited metabolic diseases. *J Inherit Metab Dis* 1994; 17: 330-332.
- Bamforth F, Bamforth S, Poskitt K, Applegarth D, Hall J. Abnormalities of corpus callosum in patients with inherited metabolic diseases. *Lancet* 1988; 2: 451.
- Kolodny EH. Agenesis of the corpus callosum: a marker for inherited metabolic disease? *Neurology* 1989; 39: 847-848.
- 10. Dobyns WB. Agenesis of the corpus callosum and gyral malformations are frequent manifestations of nonketotic hyperglycinemia. *Neurology* 1989; 39: 817-820.
- 11. Whitehead MT, Fricke ST, Gropman AL. Structural brain defects. *Clin Perinatol* 2015; 42: 337-361.
- 12. Gropman AL. Patterns of brain injury in inborn errors of metabolism. *Semin Pediatr Neurol* 2012; 19: 203-210.
- 13. Patay Z. Metabolic disorders. In: Tortori-Donati P, Rossi A, editors. Pediatric neuroradiology: brain, head, neck and spine. 1st edition. Berlin (Germany): Springer; 2009. p. 158-160.
- Barkovich JA, Patay Z. Metabolic, toxic, and inflammatory brain disorders. In: Barkovich AJ, Raybaud C, editors. Pediatric neuroimaging. 5th edition. Philadelphia (PA): Lippincott Williams & Wilkins; 2012. p. 81-83.
- Poretti A1, Blaser SI, Lequin MH, Fatemi A, Meoded A, Northington FJ, et al. Neonatal neuroimaging findings in inborn errors of metabolism. *J Magn Reson Imaging* 2013; 37: 294-312.

- 16. Viswanathan M, Treiman KA, Kish-Doto J, Middleton JC, Coker-Schwimmer EJ, Nicholson WK. Folic Acid Supplementation for the Prevention of Neural Tube Defects: An Updated Evidence Report and Systematic Review for the US Preventive Services Task Force. JAMA 2017; 317: 190-203.
- Harris BS, Bishop KC, Kemeny HR, Walker JS, Rhee E, Kuller JA. Risk Factors for Birth Defects. *Obstet Gynecol Surv* 2017; 72: 123-135.
- Lee RW, Conley SK, Gropman A, Porter FD, Baker EH. Brain magnetic resonance imaging findings in Smith-Lemli-Opitz syndrome. *Am J Med Genet A* 2013; 161A: 2407-2419.
- 19. Gropman AL. Neuroimaging in mitochondrial disorders. *Neurotherapeutics* 2013; 10: 273-285.
- Kanungo S, Soares N, He M, Steiner RD. Sterol metabolism disorders and neurodevelopment-an update. *Dev Disabil Res Rev* 2013; 17: 197-210.
- 21. Brown GK. Congenital brain malformations in mitochondrial disease. *J Inherit Metab Dis* 2005; 28: 393-401.
- 22. Mohammad SA, Abdelkhalek HS. Nonketotic hyperglycinemia: spectrum of imaging findings with emphasis on diffusionweighted imaging. *Neuroradiology* 2017; 59: 1155-1163.
- Ng SB, Buckingham KJ, Lee C, Bigham AW, Tabor HK, Dent KM, et al. Exome sequencing identifies the cause of a mendelian disorder. *Nat Genet* 2010; 42: 30-35.
- 24. Shaheen R, Rahbeeni Z, Alhashem A, Faqeih E, Zhao Q, Xiong Y, et al. Neu-Laxova syndrome, an inborn error of serine metabolism, is caused by mutations in PHGDH. *Am J Hum Genet* 2014; 94: 898-904.
- Hoover-Fong JE, Shah S, Van Hove JL, Applegarth D, Toone J, Hamosh A. Natural history of nonketotic hyperglycinemia in 65 patients. *Neurology* 2004; 63: 1847-1853.
- 26. Pirot N, Crahes M, Adle-Biassette H, Soares A, Bucourt M, Boutron A, et al. Phenotypic and Neuropathological Characterization of Fetal Pyruvate Dehydrogenase Deficiency. *J Neuropathol Exp Neurol* 2016; 75: 227-238.
- Miles L, Greiner HM, Mangano FT, Horn PS, Leach JL, Miles MV. Cytochrome c oxidase deficit is associated with the seizure onset zone in young patients with focal cortical dysplasia Type II. *Metab Brain Dis* 2015; 30: 1151-1160.
- Feraco P, Mirabelli-Badenier M, Severino M, Alpigiani MG, Di Rocco M, Biancheri R, et al. The shrunken, bright cerebellum: a characteristic MRI finding in congenital disorders of glycosylation type 1a. *AJNR Am J Neuroradiol* 2012; 33: 2062-2067.
- Höck M, Wegleiter K, Ralser E, Kiechl-Kohlendorfer U, Scholl-Bürgi S, Fauth C, et al. ALG8-CDG: novel patients and review of the literature. *Orphanet J Rare Dis* 2015; 10: 73.
- 30. Lepais L, Cheillan D, Frachon SC, Hays S, Matthijs G, Panagiotakaki E, et al. ALG3-CDG: Report of two siblings with antenatal features carrying homozygous p.Gly96Arg mutation. *Am J Med Genet A* 2015; 167A: 2748-2754.
- Mohebbi MR, Rush ET, Rizzo WB, Banagale RC. Zellweger syndrome and associated brain malformations: report of a novel Peroxin1 (PEX1) mutation in a Native American infant. *J Child Neurol* 2012; 27: 1589-1592.

- 32. Rieger D, Auerbach S, Robinson P, Gropman A. Neuroimaging of lipid storage disorders. *Dev Disabil Res Rev* 2013; 17: 269-282.
- Kerrigan JF, Aleck KA, Tarby TJ, Bird CR, Heidenreich RA. Fumaric aciduria: clinical and imaging features. *Ann Neurol* 2000; 47: 583-588.
- 34. Khan A, Wei XC, Snyder FF, Mah JK, Waterham H, Wanders RJ. Neurodegeneration in D-bifunctional protein deficiency: diagnostic clues and natural history using serial magnetic resonance imaging. *Neuroradiology* 2010; 52: 1163-1166.
- 35. Jurecka A, Jurkiewicz E, Tylki-Szymanska A. Magnetic resonance imaging of the brain in adenylosuccinate lyase deficiency: a report of seven cases and a review of the literature. *Eur J Pediatr* 2012; 171: 131-138.
- 36. Boemer F, Deberg M, Schoos R, Caberg JH, Gaillez S, Dugauquier C, et al. Diagnostic pitfall in antenatal manifestations of CPT II deficiency. *Clin Genet* 2016; 89: 193-197.
- 37. Rego JI, Rocha AJ, Segatelli V, Oliveira EC. Imaging features that allow for the recognition of Menkes disease. *Arq Neuropsiquiatr* 2014; 72: 396.
- Bindu PS, Christopher R, Mahadevan A, Bharath RD. Clinical and imaging observations in isolated sulfite oxidase deficiency. J Child Neurol 2011; 26: 1036-1040.
- Mohammad SA, Abdelkhalek HS, Ahmed KA, Zaki OK. Glutaric aciduria type 1: neuroimaging features with clinical correlation. *Pediatr Radiol* 2015; 45: 1696-1705.
- Mumtaz HA, Gupta V, Singh P, Marwaha RK, Khandelwal N. MR imaging findings of glutaric aciduria type II. *Singapore Med J* 2010; 51: e69-e71.
- 41. Friedman SD, Ishak GE, Poliachik SL, Poliakov AV, Otto RK, Shaw DW, et al. Callosal alterations in pyridoxine-dependent epilepsy. *Dev Med Child Neurol* 2014; 56: 1106-1110.
- 42. Jain-Ghai S, Mishra N, Hahn C, Blaser S, Mercimek-Mahmutoglu S. Fetal onset ventriculomegaly and subependymal cysts in a pyridoxine dependent epilepsy patient. *Pediatrics* 2014; 133: e1092-e1096.
- 43. Shah S, Freeman E, Wolf V, Murthy S, Lotze T. Intracranial optic nerve enlargement in infantile Krabbe disease. *Neurology* 2012; 78: e126.
- Allen RJ, Brunberg J, Schwartz E, Schaefer AM, Jackson G. MRI characterization of cerebral dysgenesis in maternal PKU. *Acta Paediatr Suppl* 1994; 407: 83-85.
- 45. Alfadhel M, Alrifai MT, Trujillano D, Alshaalan H, Al Othaim A, Al Rasheed S, et al. Asparagine Synthetase Deficiency: New Inborn Errors of Metabolism. *JIMD Rep* 2015; 22: 11-16.
- 46. García-Cazorla A, Rabier D, Touati G, Chadefaux-Vekemans B, Marsac C, de Lonlay P, et al. Pyruvate carboxylase deficiency: metabolic characteristics and new neurological aspects. *Ann Neurol* 2006; 59: 121-127.
- 47. Alqahtani E, Huisman TA, Boltshauser E, Scheer I, Güngör T, Tekes A, et al. Mucopolysaccharidoses type I and II: new neuroimaging findings in the cerebellum. *Eur J Paediatr Neurol* 2014; 18: 211-217.