# **Clinical Image**

Submitted by: Alanoud Almutairi, MD, Khalid Hundallah, MD.

From the Division of Neurology, Department of Pediatrics, Prince Sultan Military Medical City, Riyadh, Kingdom of Saudi Arabia.

E-mail: khundallah@psmmc.med.sa

ORCID ID: https://orcid.org/0000-0003-2570-8462

Notice: Authors are encouraged to submit clinical images for possible publication in the Journal. These may be in any field of Clinical Neurosciences, and should approximately follow the format used here. Please address any submissions to the Assistant Editor, Neurosciences Journal, Prince Sultan Military Medical City, PO Box 7897, Riyadh 11159, Kingdom of Saudi Arabia.

E-mail: malaskar@psmmc.med.sa

# **Tuberous sclerosis**

#### **Clinical Presentation**

An 11-year-old boy presented to the pediatric neurology clinic for evaluation of seizures. On examination, he has multiple hypopigmented lesions. His brain MRI is shown in Figure 1.

### **Questions:**

- 1. What is the name of this lesion?
  - A. Subependymal nodules.
  - B. Subependymal giant cell astrocytoma.
  - C. Periventricular heterotopia
  - D. Choroid plexus papilloma
- 2. What is the most likely diagnosis?
  - A. Tuberous sclerosis complex.
  - B. Neurofibromatosis type 1.
  - C. Hypomelanosis of Ito.
  - D. Sturge-Weber syndrome.

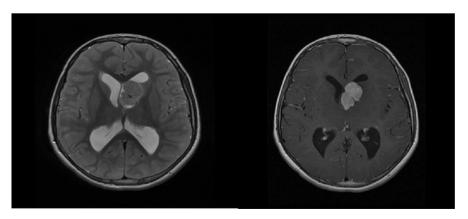

Figure 1 - Brain MRI of 11-year-old boy presented to the Pediatric Neurology Clinic for evaluation of seizures.

doi: 10.17712/nsj.2019.4.20190107

www.nsj.org.sa Neurosciences 2019; Vol. 24 (4) 335

# Clinical Image

- 3. Which of the following statements is correct regarding the genetics of this disease?
  - A. It is autosomal dominant with variable penetrance
  - B. It is autosomal dominant with complete penetrance
  - C. It can be caused by a mutation in TSC1 gene that encodes for the protein tuberin
  - D. It can be caused by a mutation in TSC2 gene that encodes for the protein hamartin
- 4. What is the best management of lesion shown in Figure 1?
  - A. Anti epileptic drugs
  - B. Radiotherapy
  - C. No treatment
  - D. mTOR inhibitors
- 5. Which of following is a major criterion for diagnosis of TSC?
  - A. Meningioma
  - B. Vestibular schwannoma
  - C. Subependymal nodules
  - D. Optic glioma
  - E. Neurofibroma

## **Answers & Discussion**

#### 1. B

It is a low-grade brain tumor (WHO grade 1) that arise within the ventricles of brain (Foramen of Monro). It is commonly associated with tuberous sclerosis complex (TSC). One of major criteria of diagnosis TSC.<sup>1</sup>

### 2. A

Tuberous sclerosis complex is a genetic disorder affecting cellular differentiation, proliferation and migration resulting in variety of hamartomatous lesions that may affect every organ system of body.<sup>1</sup>

#### 3. A

Tuberous sclerosis complex is an autosomal dominant disorder with variable penetrance. Tuberous sclerosis complex is caused either by a mutation in *TSC1* gene on chromosome 9 that encodes for protein hamartin or by a mutation in *TSC2* gene on chromosome 16 that encodes for protein tuberin.<sup>2</sup>

#### 4. D

Rapamycin and everolimus, an mTOR inhibitors, has been shown to reduce the size of subependymal gaint cell tumors in TSC.<sup>3</sup>

#### 5. C

Major criteria:

- Angiofibromas (3 or more) or forehead plaque
- Hypomelanotic macules (3 or more)

- Ungual fibromas (2 or more)
- Shagreen patch
- Multiple retinal hamartomas
- Cortical dysplasias (more than 3). This includes tubers and cerebral white matter radial migration lines.
- Subependymal nodule(s)
- Subependymal giant cell astrocytoma(s)
- Cardiac rhabdomyoma
- Lymphangioleiomyomatosis (LAM)
- Angiomyolipomas (2 or more) e common.<sup>3</sup>

#### References

- Northrup H, Krueger DA, the International Tuberous Sclerosis Complex Consensus Group. Tuberous Sclerosis Complex Diagnostic Criteria Update: Recommendations of the 2012 International Tuberous Sclerosis Complex Consensus Conference. *Pediatr Neurol* 2013; 49: 243-254.
- 2. Major P. Potential of mTOR inhibitors for the treatment of subependymal giant cell astrocytomas in tuberous sclerosis complex. *Aging (Albany NY)* 2011; 3: 189-191.
- 3. Benito AE, Arreguin FE, Almazan BO, BaÁ Âos EJ, Navarro BM, Carbajal JF. Subependymal giant cell astrocytoma in pediatric patients with tuberous sclerosis complex treated with mTOR inhibitors: One center experience. *Journal of Clinical Oncology* 2016; 34: e22001-e22001.

www.nsj.org.sa Neurosciences 2019; Vol. 24 (4) 337