## Seminal vesicle schwannoma with chronic hemorrhage

Ting Li, BM, Yong-Fang Zhang, BM, Zhou-Liang Yang, BM, Zhuo-Peng Ying, MM.

## ABSTRACT

تعتبر الأورام الشفانية أورام حميدة تنشأ من خلايا شوان، ومع ذلك الأورام الشفانية في الحويصلات المنوية نادرة للغاية . نستعرض في هذا التقرير رجلا يبلغ من العمر 54 عامًا اكتشفنا بالصدفة كتلة حويصلة منوية على الجانب الأيمن أثناء فحص الموجات فوق الصوتية الروتيني . كشف التصوير الإضافي، يما في ذلك التصوير بالرنين المغناطيسي والتصوير المقطعي المحوس المعزز بالتباين، كتلة محددة جيدًا ومغلفة مع شدة إشارة غير متجانسة تشير إلى وجود ورم شفاني . أكد الفحص النسيجي وجود ورم شفاني ، يتميز بتعبير إيجابي عن 100 – 8 وNSE ومؤشر Ki67 بنسبة 5%. خضع المريض لاستفصال بالمنظار بنجاح دون مضاعفات وظل بدون أعراض لأكثر من شهر . تؤكد هذه الحالة على أهمية دمج التصوير بالرنين المغناطيسي والنتائج النسيجية المرضية لتشخيص أورام الشفانية في الحويصلات المنوية بدقة وتوجيه الإدارة الجراحية المناسبة ، مما يسلط الضوء على الحاجة إلى زيادة وعي الأطباء بهذا الورم النادر.

Schwannomas are benign tumors originating from Schwann cells, with seminal vesicle schwannomas being exceedingly rare. This report describes a 54-yearold man with an incidental discovery of a right-sided seminal vesicle mass during a routine ultrasound examination. Further imaging, including MRI and contrast-enhanced CT scans, revealed a well-defined, encapsulated mass with heterogeneous signal intensity suggestive of schwannoma. Histopathological examination confirmed schwannoma, marked by positive S-100 and NSE expression and a Ki67 index of 5%. The patient underwent successful laparoscopic resection without complications and remained asymptomatic for over a month. This case underscores the importance of integrating MRI and histopathological findings to accurately diagnose seminal vesicle schwannomas and guide appropriate surgical management, highlighting the need for increased clinician awareness of this rare tumor.

> Neurosciences 2025; Vol. 30 (1): 59-63 doi: 10.17712/nsj.2025.1.20240073

From the Department of Radiology (Li, Zhang), Department of Pathology (Yang), First People's Hospital of Yongkang City, Yongkang City, and from Jinhua Central Hospital (Ying), Jinhua City, Zhejiang Province, China

Received 9th July 2024. Accepted 6th November 2024.

Address correspondence and reprint request to: Dr. Zhuo-Peng Ying, Jinhua Central Hospital, Jinhua City, Zhejiang Province, China. E-mail: yzp13857958946@163.com ORCID ID: https://orcid.org/0009-0007-2691-1100

C chwannoma, also known as neurilemmoma, is a Obenign tumor of the peripheral nerves composed of Schwann cells. This type of tumor represents the most common benign peripheral nerve tumor in adults and can affect individuals of any age and occur in various parts of the body.1 These tumors are more commonly found in regions such as the head, neck, and mediastinum, whereas their occurrence in the seminal vesicle is exceedingly rare, with fewer than 30 cases reported in the literature.<sup>2</sup> This tumor affects individuals in middle to young adulthood and often presents with nonspecific symptoms. Symptoms typically appear only when the tumor has grown significantly enough to compress adjacent organs. Most cases are discovered incidentally during imaging for unrelated conditions, often mimicking other pelvic masses. This rarity of seminal vesicle schwannomas often poses diagnostic challenges due to limited awareness among clinicians and radiologists. In this report, we describe a case of seminal vesicle schwannoma, highlighting unique characteristics identified through magnetic resonance imaging (MRI) and corroborated by histopathological examination of the biopsy specimen.

**Case Report.** *Patient information.* A 54-year-old male was incidentally found to have a right-sided seminal vesicle mass by ultrasound during a routine physical examination (Table 1). Subsequent contrastenhanced computed tomography (CT) scan revealed a lesion at the anterior margin of the right seminal vesicle gland. The patient reported no urinary symptoms and had no significant medical history, including drug allergies, genetic diseases, or psychiatric disorders. Concerned about disease progression, he sought care at our hospital.

*Clinical findings.* Physical examination was unremarkable except for a mildly enlarged prostate with no palpable nodules on digital rectal examination.

**Disclosure.** The authors declare no conflicting interests, support or funding from any drug company.



Diagnostic assessment. Laboratory tests, including blood biochemistry, complete blood count, and tumor markers, were normal. CT scan revealed a round, low-density nodule in the right seminal vesicle with a heterogeneous internal structure, showing higher central and lower peripheral densities. Contrastenhanced CT showed progressive lesion enhancement and displacement of nearby venous structures. MRI revealed a round lesion with low signal intensity on T1-weighted images and high peripheral signal intensity with intermediate to low central intensity on T2-weighted, fat-suppressed images, displaying characteristics such as the "entering-and-exiting-nerve sign" and the "fascicular sign" (Figures 1A-B). Diffusionweighted imaging (b50) showed low signal intensity (Figure 1C). The lesion measured approximately 21 mm × 24 mm and exhibited multifocal linear enhancement suggestive of vascular structures on contrast-enhanced scans (Figures 1D-E), distinct from the prostate gland. The B50 sequence shows intermediate signal intensity in the central area, suggesting hemorrhage.

Due to diagnostic uncertainty, a percutaneous biopsy was performed. HE-stained histological examination showed spindle cell proliferation (Figure 2), indicative of a schwannoma characterized by locally active cellular growth. Immunohistochemical analysis of the biopsy specimen demonstrated positive expression of S-100 and NSE, a Ki67 index of 5%, and negative expression for CD34 and Desmin (Figure 3). The patient was comprehensively diagnosed with schwannoma based on the patient's MRI features, positive S100 and NSE staining, low Ki67 expression, and negative CD34 and Desmin results.

*Therapeutic intervention.* The patient underwent laparoscopic resection of the tumor at a tertiary hospital. The surgery was successful, and no complications were observed. Postoperative diagnosis confirmed the presence of schwannoma.

*Follow-up and outcomes.* The patient remained asymptomatic during a month-long follow-up period, with no signs of recurrence or complications (Table 1).

**Discussion.** This case of a 54-year-old male with an incidentally discovered right-sided seminal vesicle schwannoma adds valuable insights to the limited body of knowledge. This case underscores that tissue biopsy remains the definitive diagnostic tool, and imaging studies are crucial in diagnosing this condition.

Although pelvic masses are often detected via ultrasound or CT scans, distinguishing schwannoma from other diseases can be challenging, even with contrast-enhanced CT scans. However, MRI enhancement can provide valuable information about tumor size, location, extent, and the presence of specific

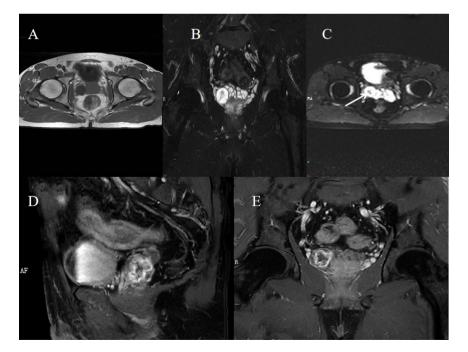

Figure 1 - Contrast-enhanced MRI scan. A) Pelvic MRI transverse section T1 sequence. B) Coronal T2 sequence shows the linear, sheet-like low signal intensity of nerve fibers. C) The B50 sequence shows low signal intensity in the central area, suggesting hemorrhage. D and E) Contrast-enhanced scans of the T1 sequence show heterogeneous enhancement with intact capsule structure and punctate vascular-like enhancement.

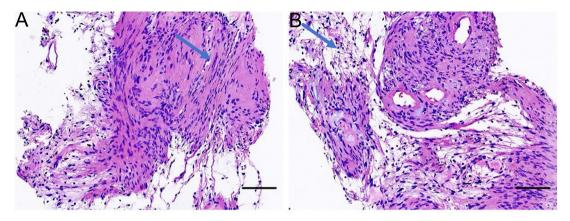

Figure 2 - The HE-stained image of the lesion tissues. Arrows indicate the dense area A) and the sparse area (B). In the dense area, tumor cells were spindle-shaped with indistinct cell boundaries. The nuclei of tumor cells were elongated and arranged in a palisade pattern. The tumor cell nuclei were round and deeply stained in the sparse area, with no significant atypia, and mucinous degeneration was observed in small areas. Additionally, a few fibers and striated muscle tissues were visible in the puncture specimen. Scale bars are 100µm.

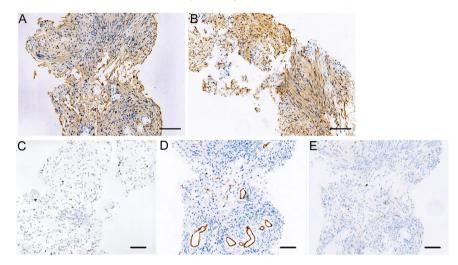

Figure 3 - Immunohistochemical staining of the lesion tissues. The images demonstrate strong positive expression of S-100 A) and NSE B), a Ki67 index of 5% C) and a negative expression for CD34 D) and Desmin E) Scale bars are 100 µm.

features. Previous case studies have indicated that seminal vesicle schwannomas typically display progressive enhancement on MRI.<sup>3</sup> However, the lesion in this case demonstrated heterogeneous enhancement due to cystic changes. The signal characteristics on the MRI enhancement T1 sequence of schwannomas depend on the proportion, arrangement, and distribution of Antoni A and Antoni B areas rather than their location. In this case, the peripheral area of the lesion showed low signal intensity on T1WI and high signal intensity on T2WI, whereas the central area showed slightly high signal intensity on T1WI and low signal intensity on T2WI. The enhanced scan demonstrated a peripheral/ biphasic pattern, with mixed high and low signals within the lesion, indicating a combination of Antoni

A and Antoni B areas and partial cystic changes. These imaging characteristics may aid in diagnosis and suggest the presence of a schwannoma.

The differential diagnosis of peripheral nerve sheath tumors in the seminal vesicle region includes seminal vesicle cysts, secondary tumorous lesions of the seminal vesicle gland, and seminal vesicle cystadenoma. Depending on their contents, seminal vesicle cysts can exhibit variable signal intensities on MRI. They typically do not show enhancement with MRI contrast, distinguishing them from schwannomas, which may show heterogeneous enhancement. Secondary tumorous lesions of the seminal vesicle gland, often secondary to prostate cancer, present with loss of the normal structure of the seminal vesicle gland, changes

Table 1 -	Timeline table.
-----------	-----------------

Dates	Relevant past medical history and interventions			
2023.3.23 Date	A 54-year-old man with no significant medical history, including drug allergies, genetic diseases, or psychiatric disorders.			
	Summaries from initial and follow-up visits	Diagnostic testing (including dates)	Interventions	
2023.3.23	Patient was incidentally found to have a right- sided seminal vesicle mass during a routine physical examination.	A right-sided seminal vesicle mass was initially found by ultrasound. Subsequent contrast-enhanced CT scan revealed a lesion at the anterior margin of the right seminal vesicle gland.	No special instructions.	
2023.3.26	The patient reported no urinary symptoms. Concerned about disease progression, he sought care at our hospital	MRI enhancement scan on 3.27 showed right seminal vesicle occupancy with hemorrhage; Puncture biopsy under ultrasound was performed on 3.28; Pathological examination on 3.30 diagnosed spindle cell soft issue tumor in the seminal vesicle department, and Schwannoma was considered.	No special medications are used, and surgery was recommended.	
2023.4.1	The patient was subsequently referred to a Higher-level hospital for laparoscopic tumor resection. The diagnosis was confirmed postoperatively. He was discharged a week later.	2023.4.3 Laparoscopic resection of pelvic mass; 2023.4.7 postoperative pathologic examination confirmed the diagnosis of Seminal Vesicle Schwannoma.	The patient underwent laparoscopic resection of the tumor with no complications.	

in MRI signal intensity, and an indistinct boundary between the seminal vesicle and the primary prostate lesion. In contrast, the schwannoma, in this case, had well-circumscribed margins. Seminal vesicle cystadenoma presents as a unilateral, multilocular, cystic-solid mass located posterior to the bladder, with a well-defined border. While this can appear similar to a schwannoma on imaging, the histopathological findings of positive S-100 and NSE expression and a low Ki67 index in our case were vital in confirming the diagnosis of schwannoma. Therefore, combining imaging features and histopathological results is crucial in accurately diagnosing seminal vesicle schwannoma and differentiating it from other potential diagnoses.

Comparing this case with previously reported cases highlights essential diagnostic and therapeutic challenges. Our case, like many others, presented with nonspecific symptoms. Previous studies<sup>4</sup> also reported incidental findings during routine imaging, underscoring the often asymptomatic nature of these tumors. Advanced imaging techniques, particularly MRI and contrast-enhanced CT scans, played a crucial role in identifying the lesion characteristics in our patients. This is consistent with findings emphasizing the importance of transrectal ultrasound and intraoperative sonography.<sup>2</sup> Histopathological confirmation, as demonstrated by positive S-100 and NSE staining in our case, remains the gold standard for diagnosis, aligning with other reports.<sup>5</sup> Surgical resection is the preferred treatment for seminal vesicle schwannomas. Our patient underwent successful laparoscopic resection, echoing the minimally invasive approaches reported in the literature.<sup>6</sup> These techniques offer favorable outcomes with reduced recovery times. The absence of complications and symptom resolution over a one-month follow-up in our patient underscores the efficacy and safety of laparoscopic surgery for this condition.

Moreover, the intra-tumoral hemorrhage observed in our case of seminal vesicle schwannoma, characterized by a low MRI signal on the b50 sequence and confirmed by hemosiderin deposition, reflects a chronic and stable bleeding process. The case reported by Funston et al. remains the only documented instance of a seminal vesicle schwannoma with intra-tumoral hemorrhage, similar to our case.7 Although their report does not explicitly classify the hemorrhage as chronic, the absence of acute clinical symptoms and the description of a focal hemorrhagic area suggest that it could also represent an old hemorrhage. In contrast, Mandl et al. describe a vestibular schwannoma with repeated hemorrhages of varying ages, as evidenced by mixed MRI signal intensities, reflecting both acute and chronic bleeding.8 This dynamic hemorrhagic behavior necessitated more vigilant management to mitigate potential neurological impacts, unlike the stable hemorrhagic presentation in our case, which allowed for planned surgical intervention. These findings underscore the significance of advanced imaging and histopathological assessment in discerning the nature of hemorrhage, guiding optimal clinical management strategies for schwannomas.

Surgical resection is the primary treatment for seminal vesicle schwannomas, particularly in cases with hemorrhage that leads to mass effect or symptomatic presentations due to the potential for recurrence if not completely excised. Open surgery has been used effectively, but it comes with higher morbidity and longer recovery times, as seen in cases where resection was combined with low anterior resection for rectal cancer.<sup>7</sup> Minimally invasive approaches, such as laparoscopic and robotic-assisted surgeries, are highly favored for their reduced postoperative pain, quicker recovery, and lower complication rates. Successful laparoscopic resections have been reported for smaller, well-defined schwannomas, providing precision and safety while minimizing trauma.9 Robotic-assisted surgery offers enhanced dexterity for complex cases, reducing tissue damage and ensuring complete tumor removal.<sup>10</sup> In our case, laparoscopic resection was chosen due to the tumor's characteristics and the presence of chronic hemorrhage, which required careful surgical planning to preserve surrounding structures. This aligns with literature recommendations for complete schwannoma excision to prevent recurrence and manage associated hemorrhage.<sup>7</sup> While conservative management may be considered for asymptomatic patients or those with surgical risks, it requires close monitoring for changes in tumor behavior. The minimally invasive nature of laparoscopic surgery, combined with favorable outcomes reported in similar cases, supported its selection in our patient's management plans.

*Conclusion.* This case shows the importance of integrating MRI and histopathological findings to accurately diagnose seminal vesicle schwannomas and guide appropriate surgical management, highlighting the need for increased clinician awareness of this rare tumor.

## References

- 1. Magalháes MJS, Pereira DVM, Oliva HNP, Duráes DTS, Caiado FL, Araújo GM, et al. Peripheral nerve schwannomas: a literature review. *Arq Bras Neurocir* 2019; 38: 308-314.
- Mínguez Ojeda C, Brasero Burgos J, Tenelanda Santillan A, Saiz A, Tagalos Muñoz AC, Subiela JD, et al. Schwannoma of the seminal vesicle: Case report and review of the literature. Urol Case Rep 2023; 50: 102494.
- Huang J, Cheng Z, Li R, Yao N, Cao J, Deng S, et al. Pelvic mass: Schwannoma of the left seminal vesicle. *Andrologia* 2018; 50: e13053.
- Pereira D, Costa G, Catarino R, Correia T, Prisco R. Schwannoma of Seminal Vesicle: A Case Report. *Cureus* 2022; 14: e32986.
- 5. Shen CY, Chow NH, Tsai YS. Seminal Vesicle Schwannoma: Transrectal and Intraoperative Sonographic Findings. *J Med Ultrasound* 2021; 29: 123-125.
- Tan Z, Zuo J, Fu S, Wang J. Laparoscopic surgery combined with the double J tube implantation for primary seminal vesicle schwannoma: A case report. *Asian J Surg* 2023; 46: 3113-3115.
- 7. Funston J, Le Vea C, Rajput A. Schwannoma of the seminal vesicle in a patient with rectal cancer. *Case Reports in Clinical Pathology* 2015; 2: 62.
- Mandl ES, Vandertop WP, Meijer OW, Peerdeman SM. Imaging-documented repeated intratumoral hemorrhage in vestibular schwannoma: a case report. *Acta Neurochir (Wien)* 2009; 151: 1325-1327.
- Lin C, Liang A, Liang S, Wang X, Meng L, Chen M. Laparoscopic surgery combined with the double-J tube implantation for the rare cystic-solid schwannoma of seminal vesicle: A Case Report and Literature Review. *Medicine (Baltimore)* 2022; 101: e29352.
- Elmer-DeWitt MA, Gill BC, Unnikrishnan R, Stephenson AJ. Seminal vesicle schwannoma presenting as rectal pain: successful robotic-assisted excision. *Transl Androl Urol* 2017; 6: 1184-1186.